MEDIAN SAGITTAL SECTION BRAIN

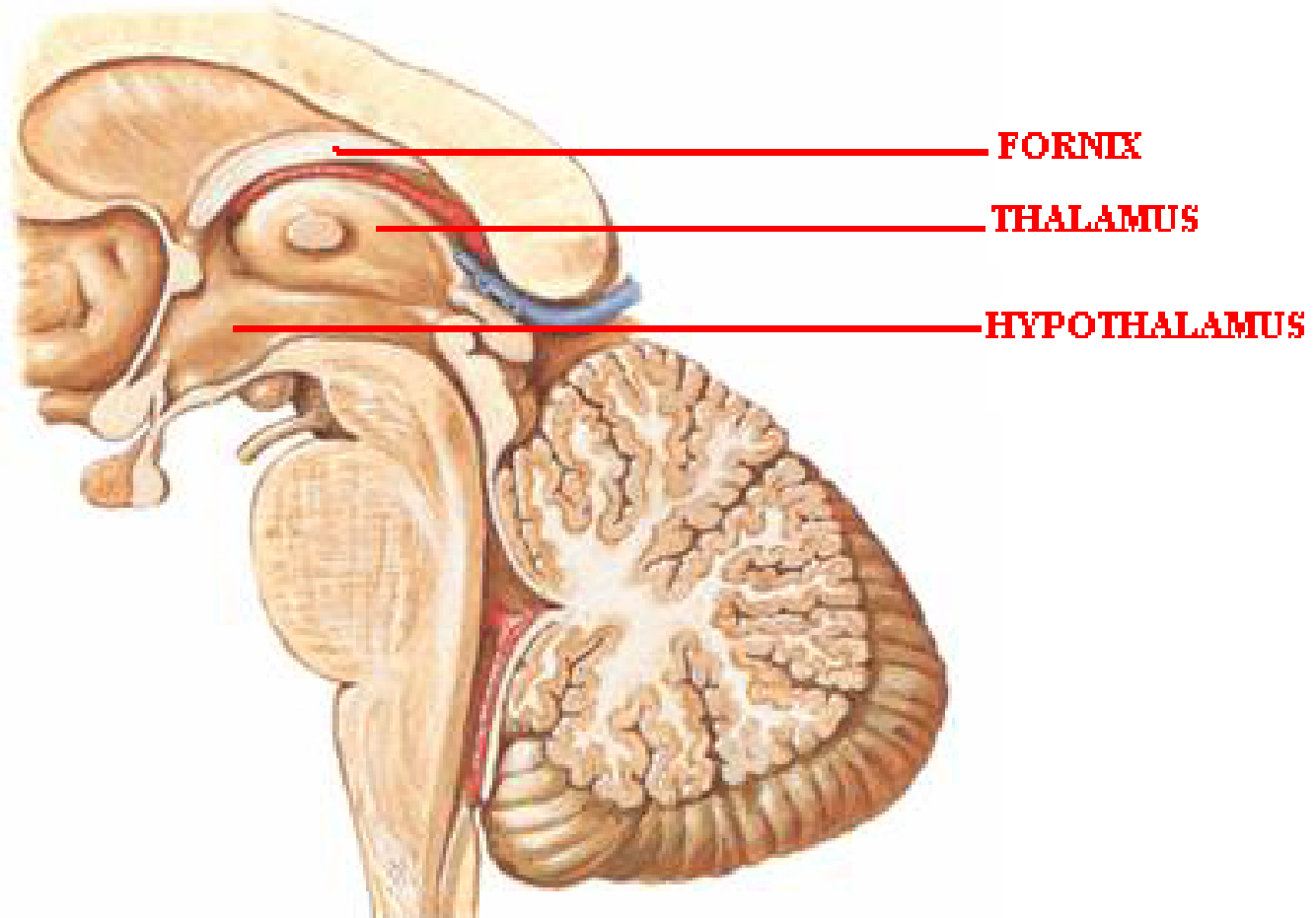

POSTEROLATERAL VIEW OF THALAMUS





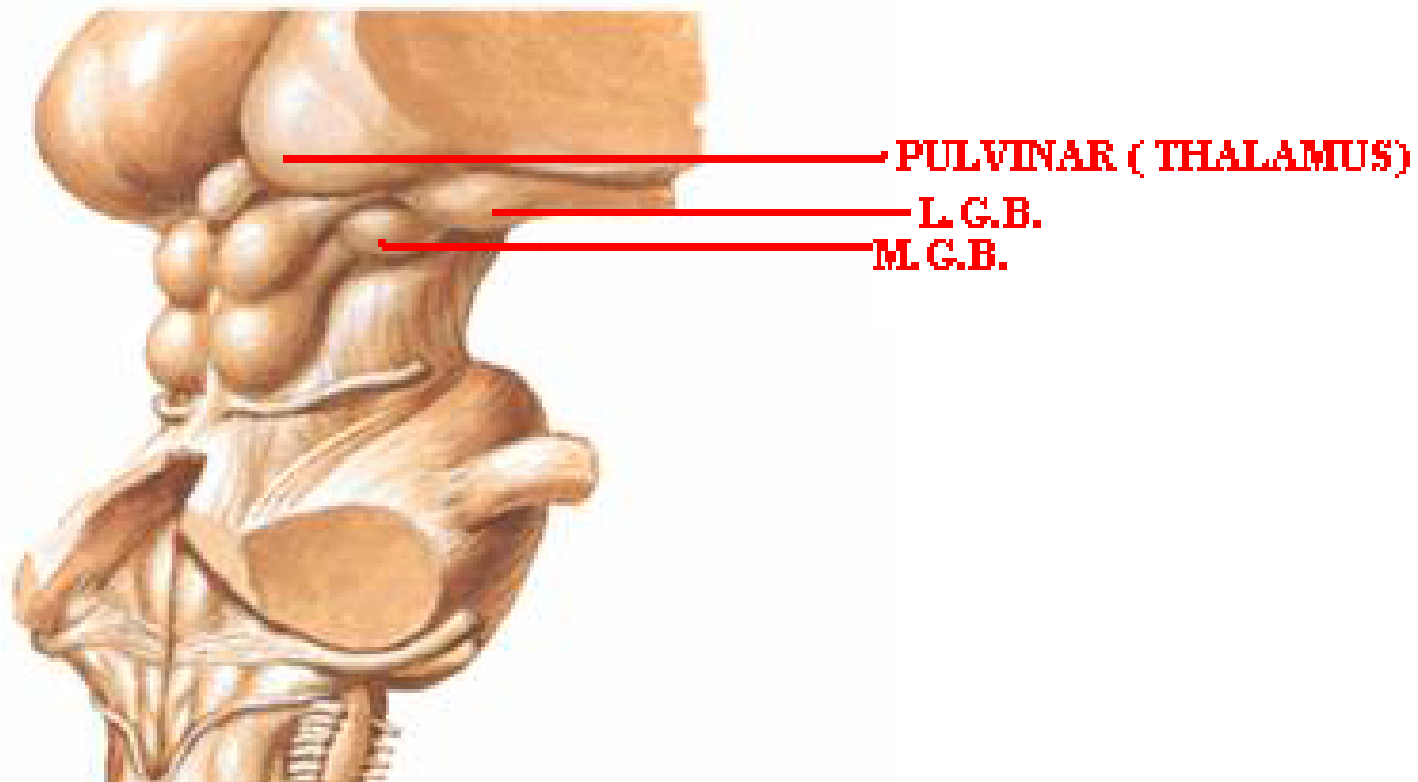

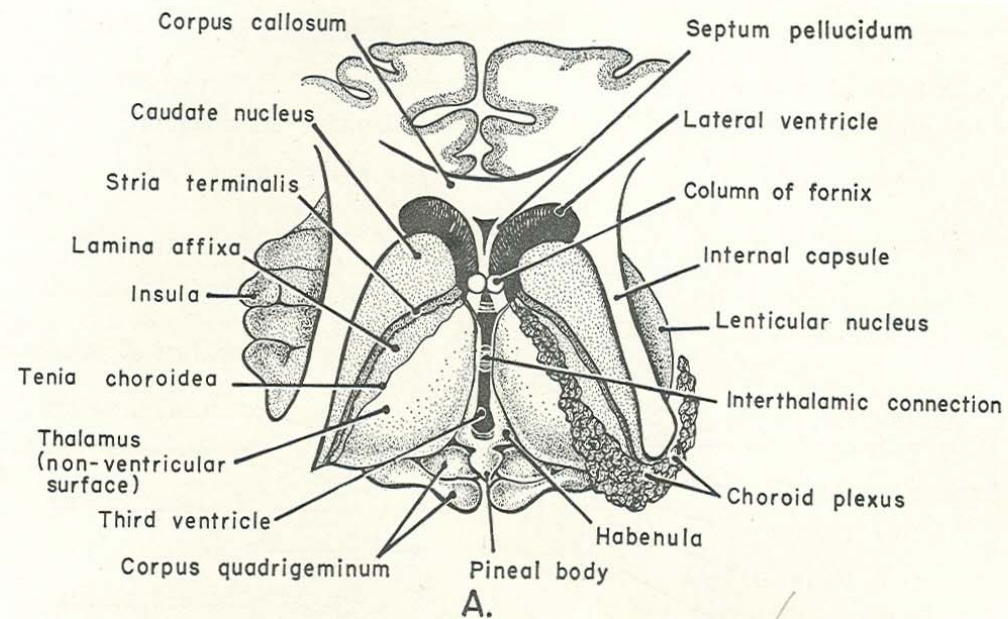

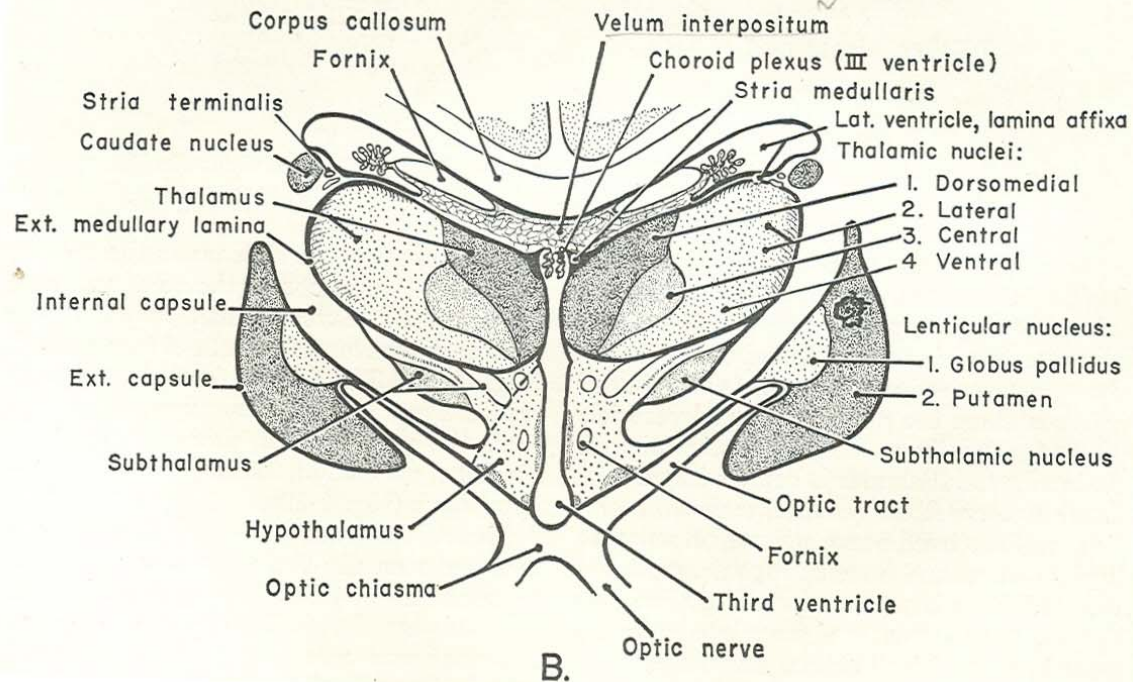

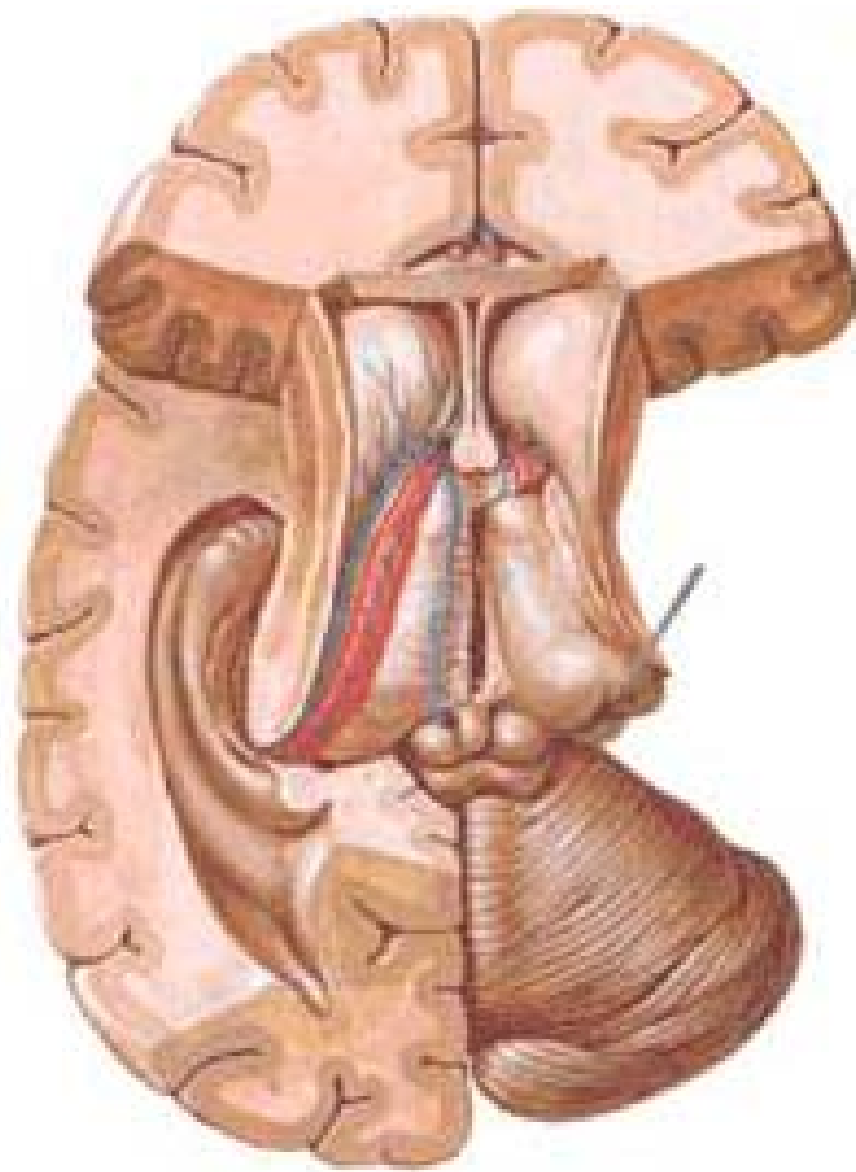

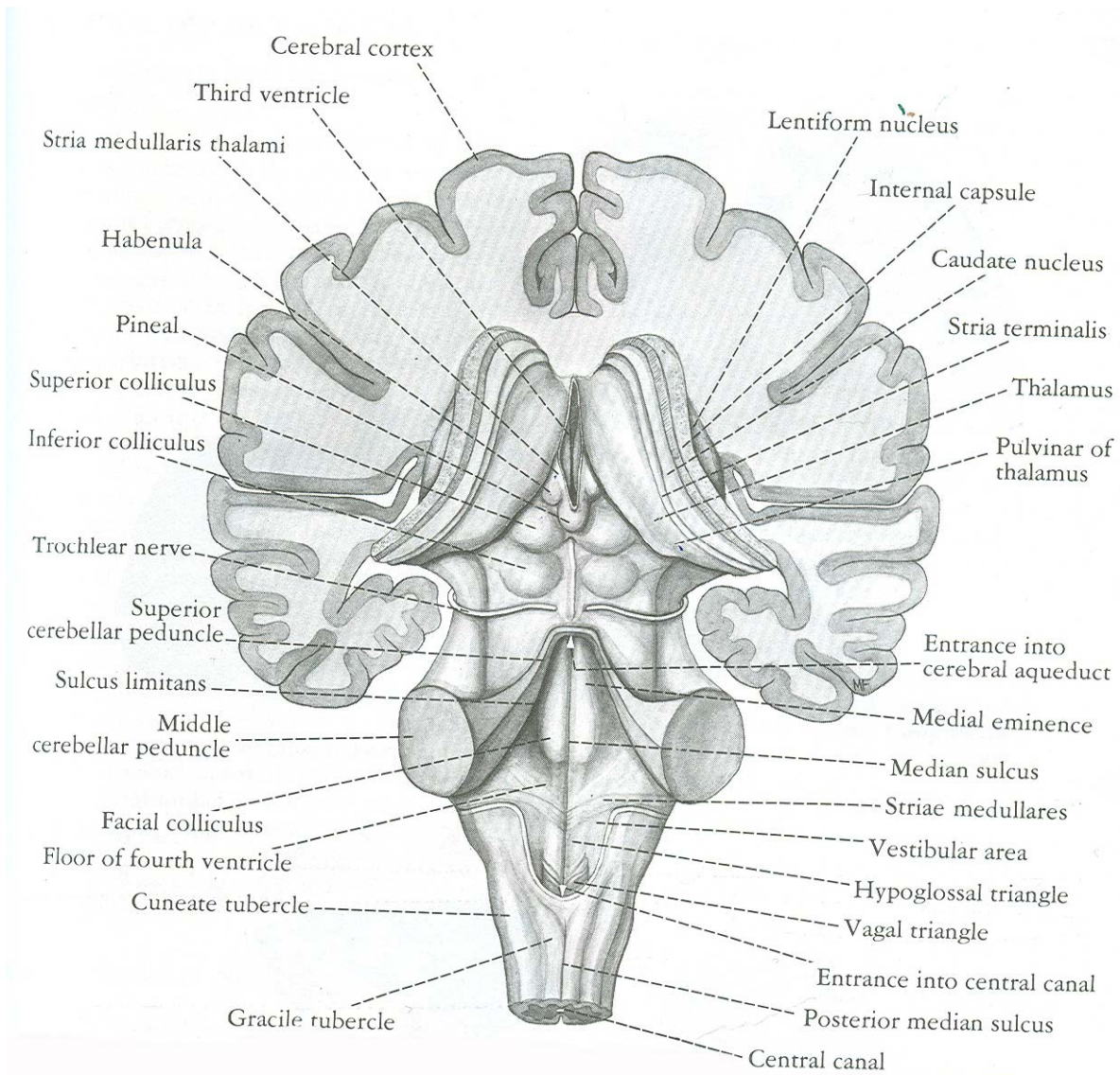

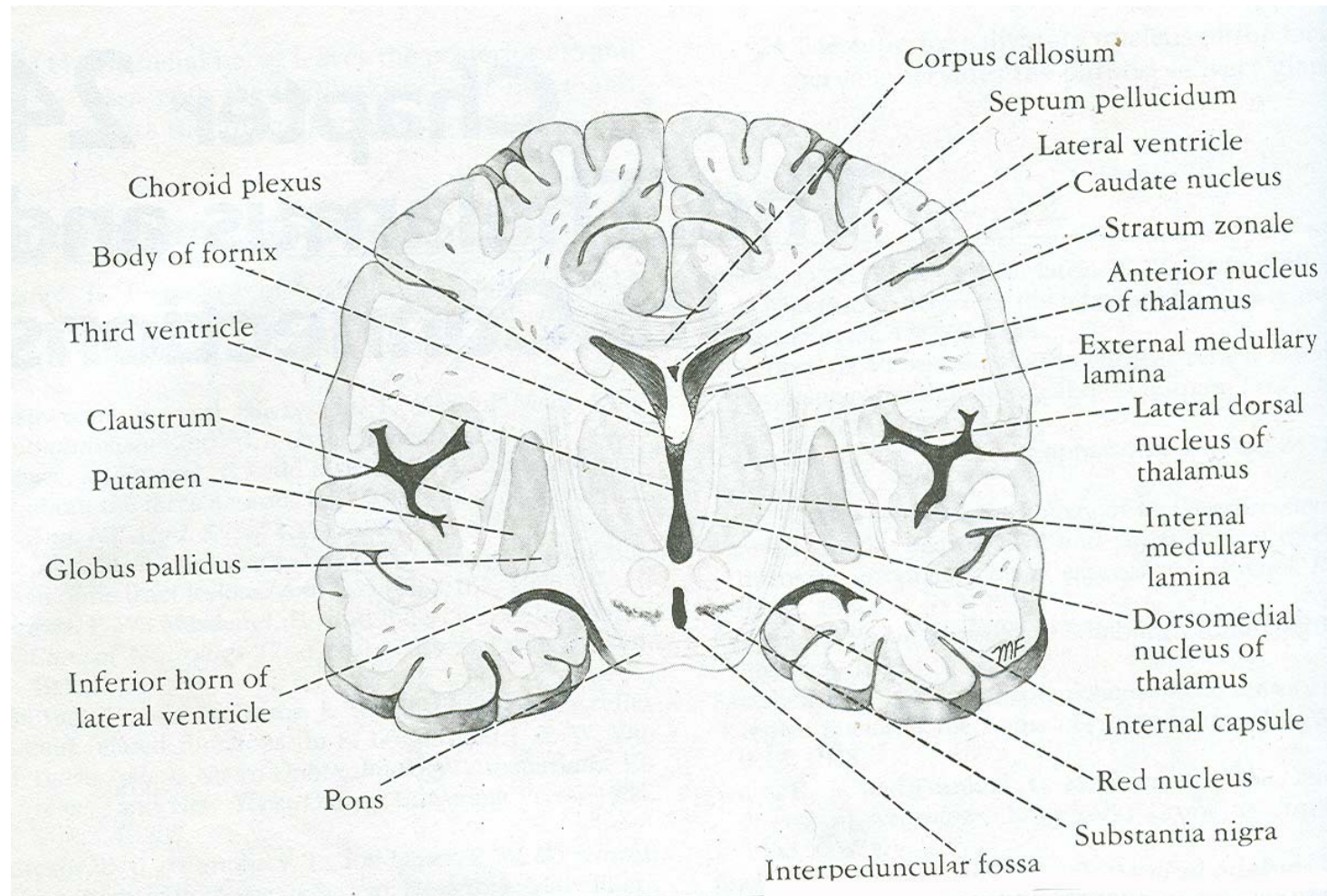

Thalamus

Schematic Section



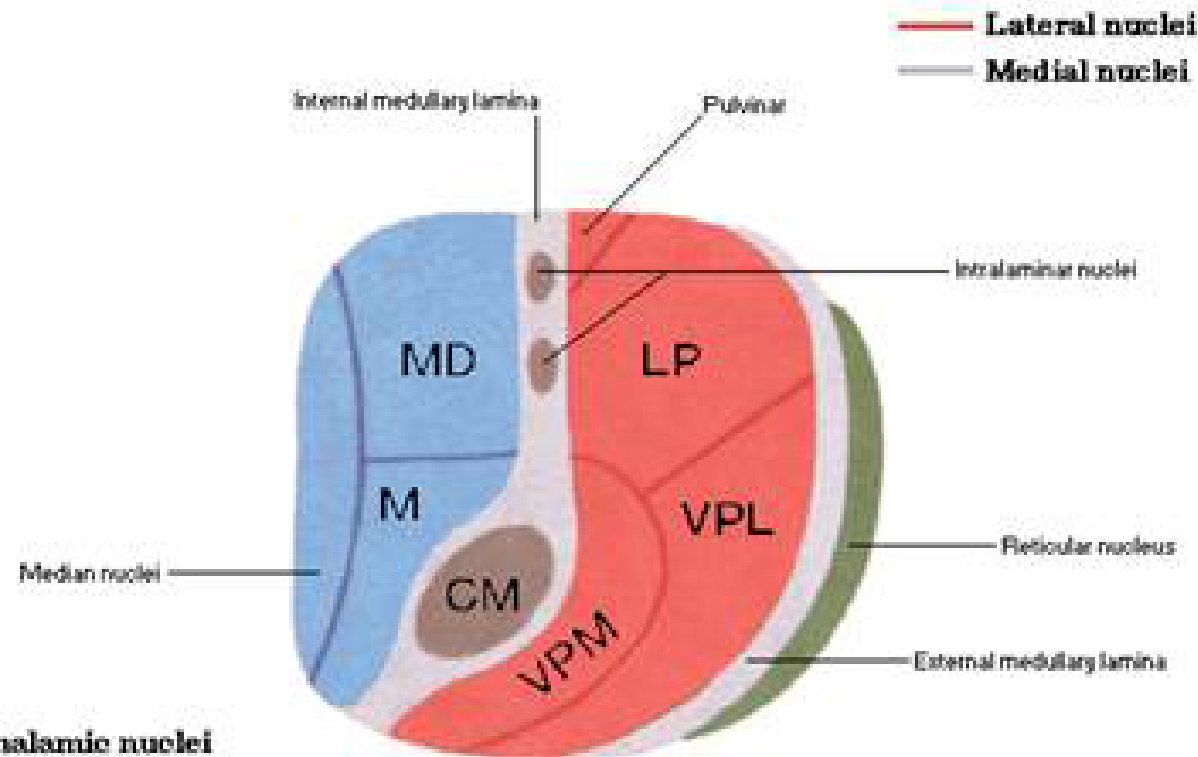

Thalamic nuclei

CM	Centromedian
LP	Lateral posterior
M	Medial
MD	Medial dorsal
VPL	Ventral posterolateral
VPM	Ventral posteromedial

Schematic section through thalamus (at level of broken line shown in plate #105C)

Thalamus

Schematic Representation of Thalamus









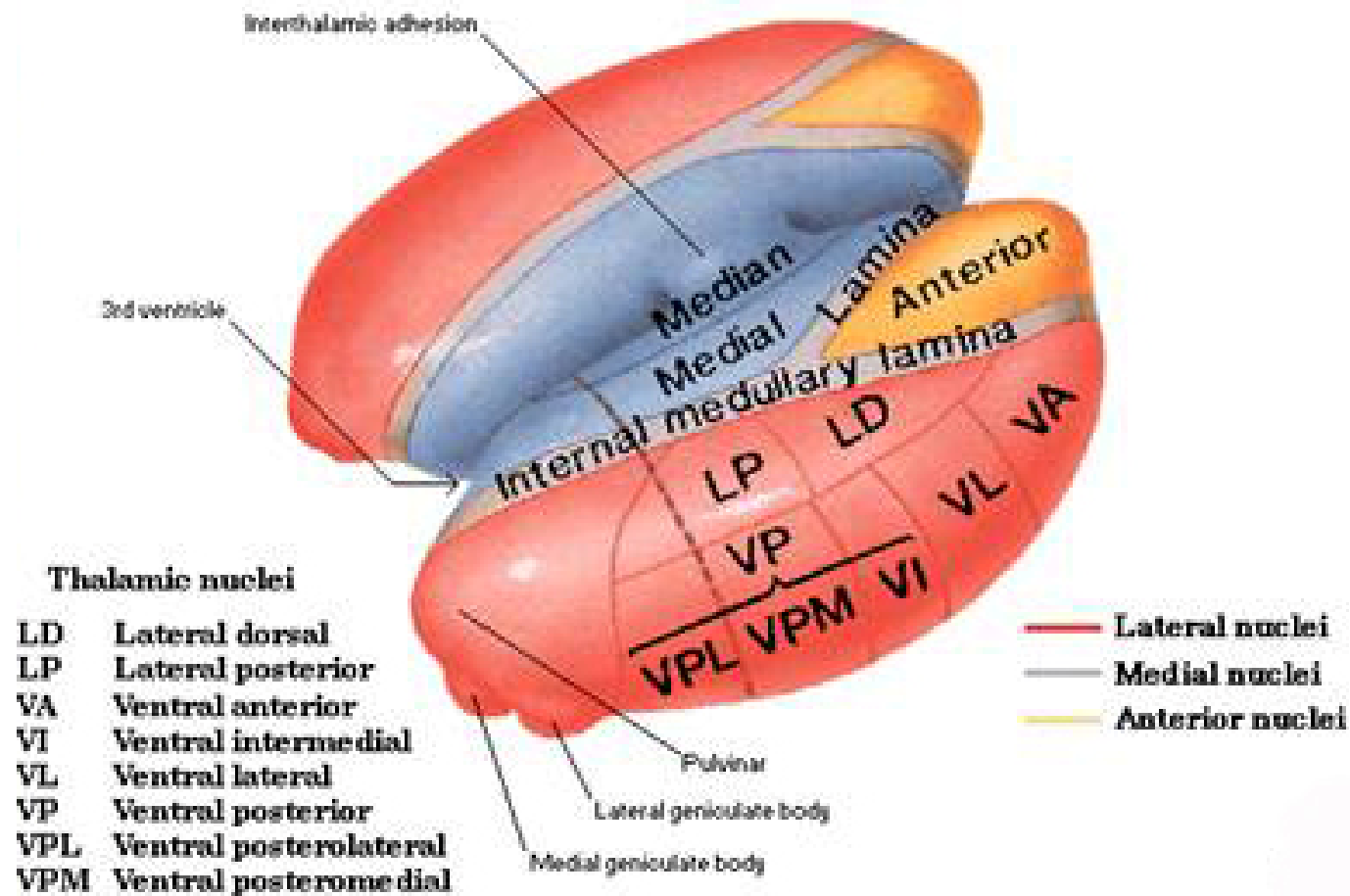

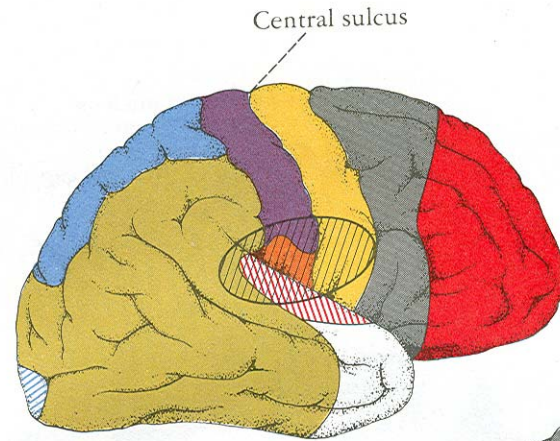

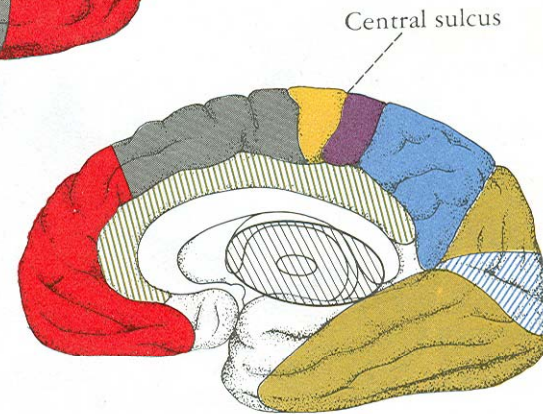

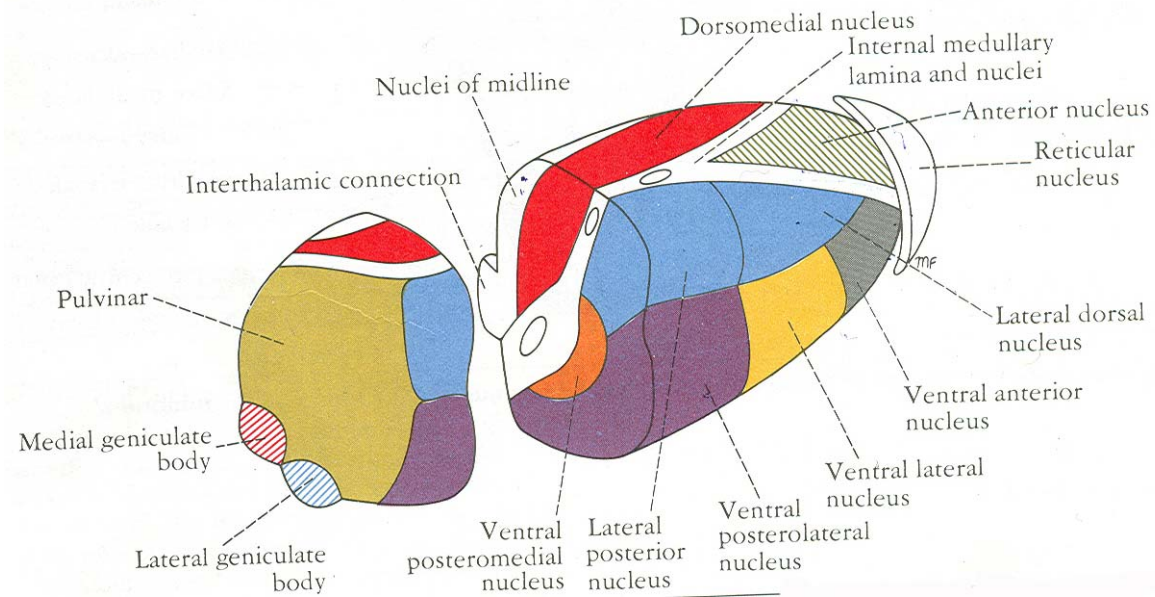

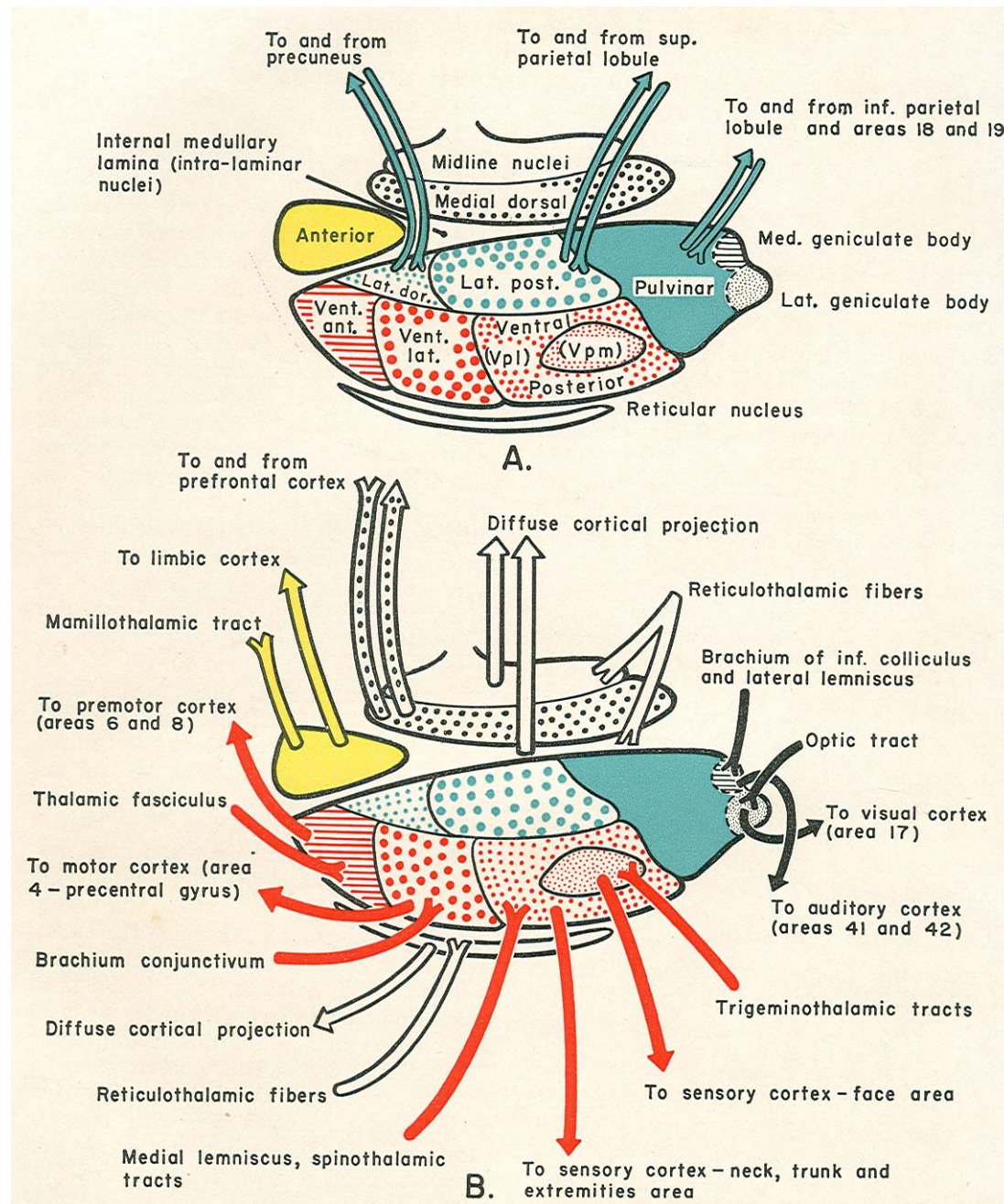

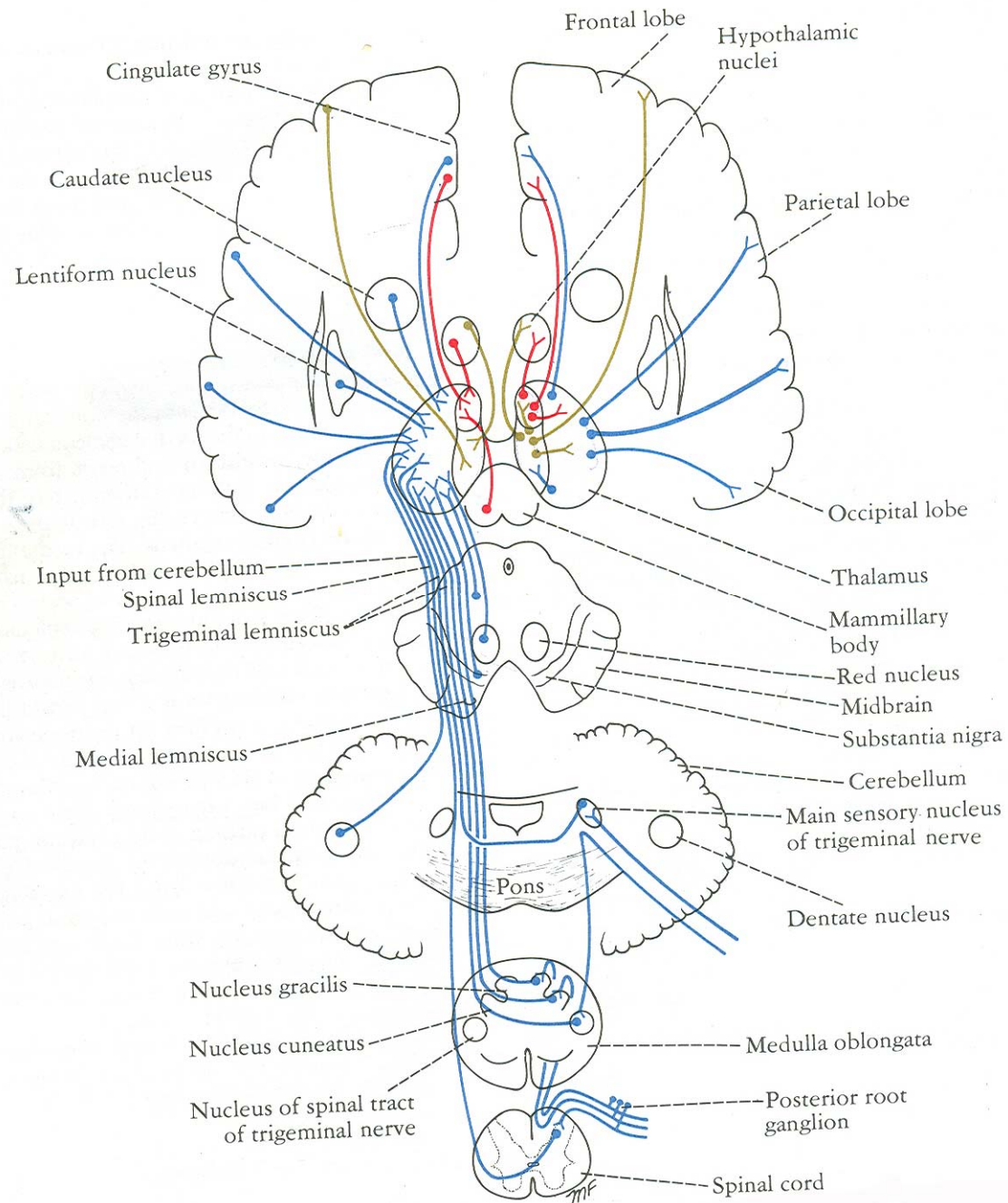

Veins of Posterior Cranial Fossa

Parts of cerebellum			
CL	Central lobule	F	Folium
P	Pyramid	TU	Tuber
C	Culmen	N	Nodule
T	Tonsil	D	Declive
U	Uvula	L	Lingula

