Duodenum- Longitudinal section



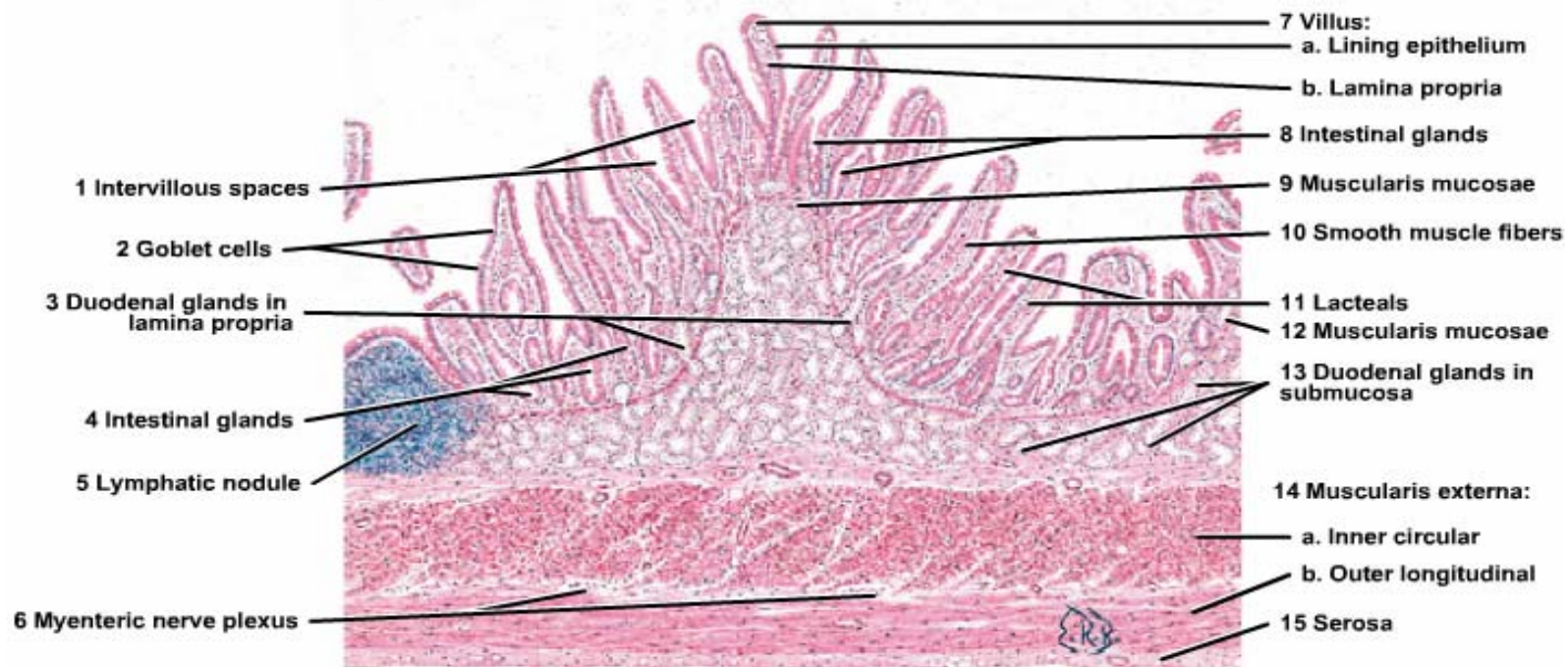

Transverse section-duodenum



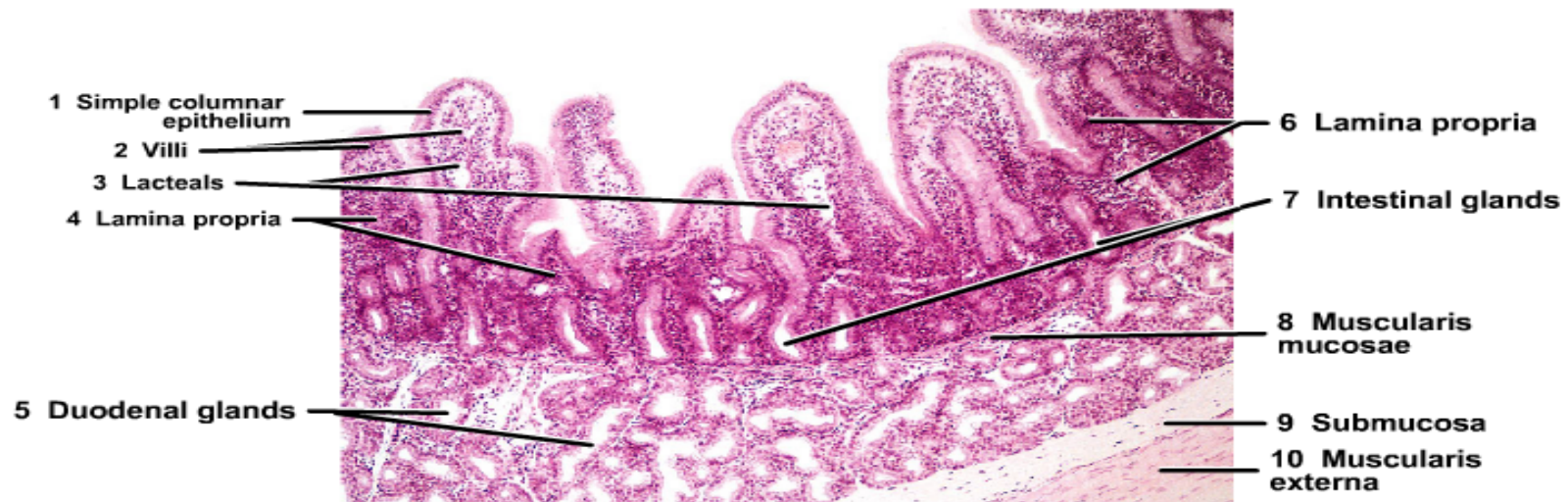

Jejunum and Ileum- Transverse section



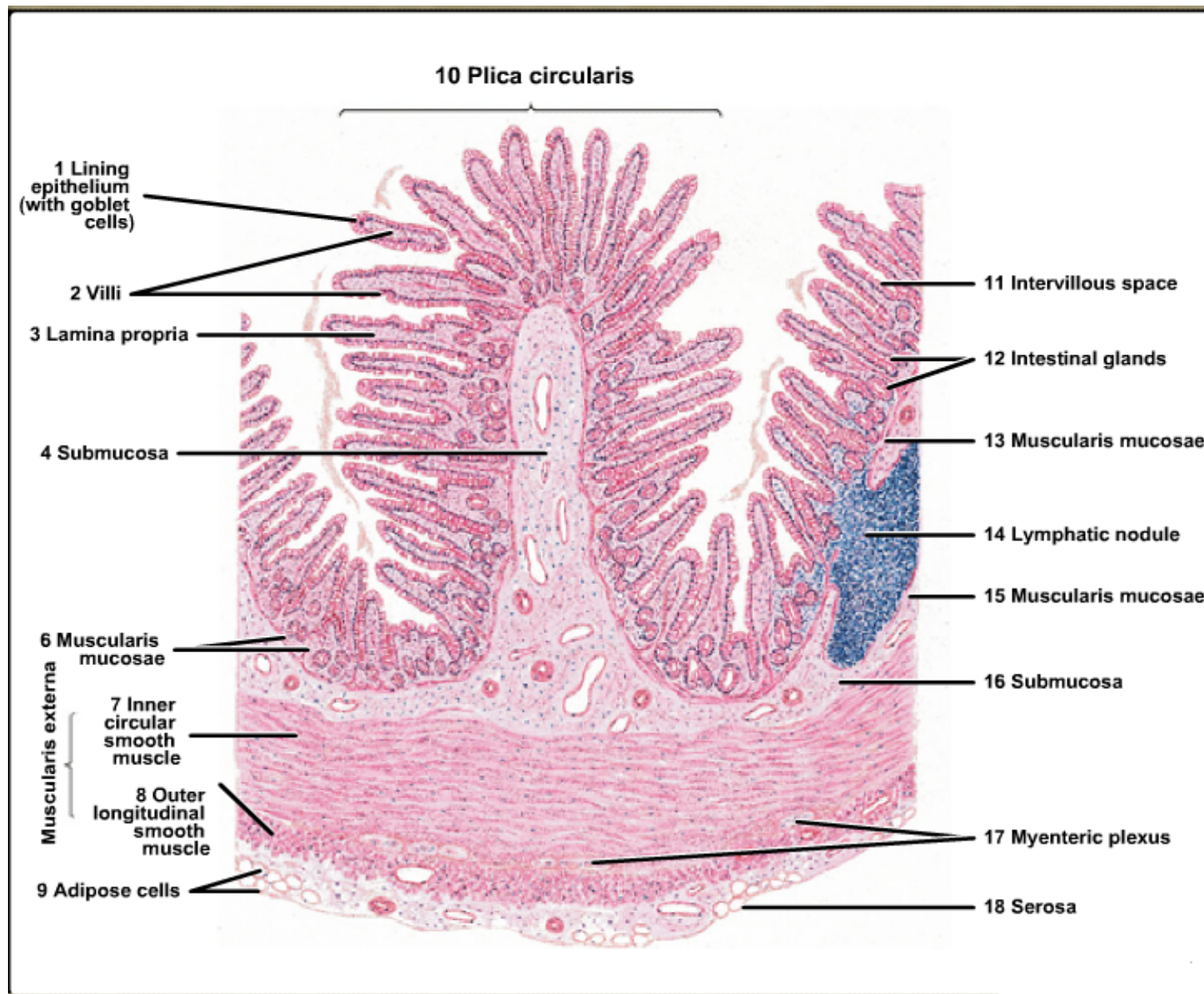

Paneth Cells



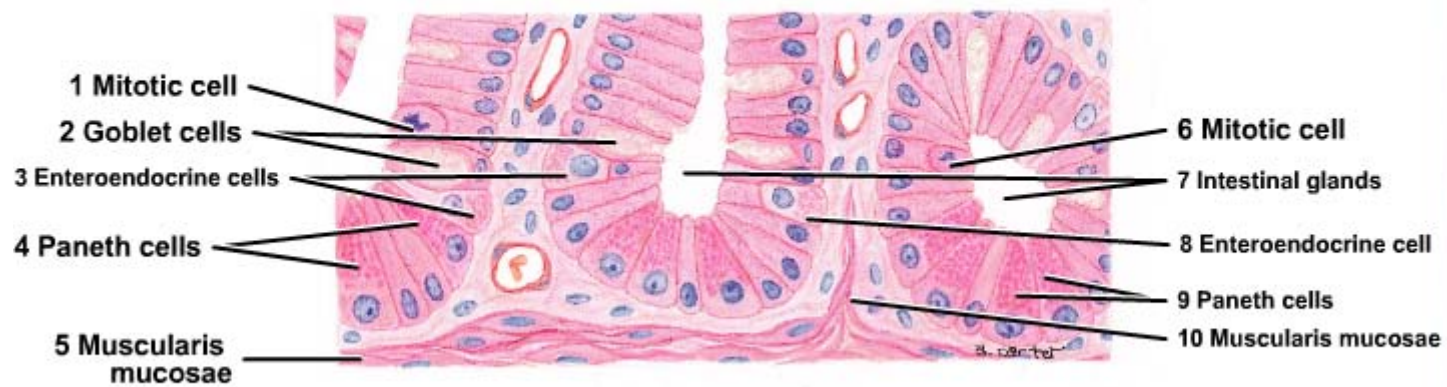

Ileum-Peyer's Patches



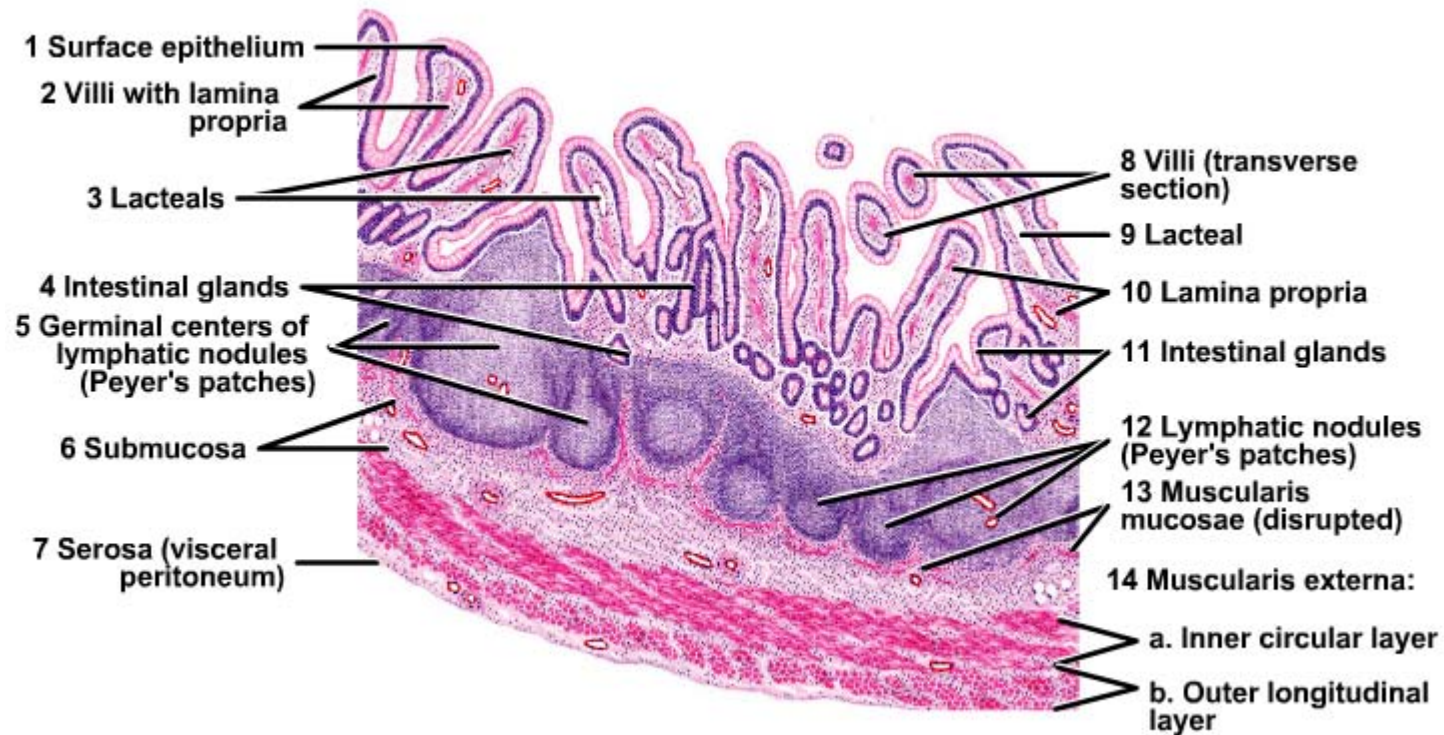

Appendix

