PHYSICAL DIAGNOSIS THE PULMONARY EXAM

WHAT SHOULD WE KNOW ABOUT THE EXAMINATION OF THE CHEST?

- LANDMARKS
- PERTINENT VOCABULARY
- SYMPTOMS
- SIGNS
- HOW TO PERFORM AN EXAM
- HOW TO PRESENT THE INFORMATION
- HOW TO FORMULATE A DIFFERENTIAL DIAGNOSIS

IMPORTANT TOPOGRAPHY OF THE CHEST



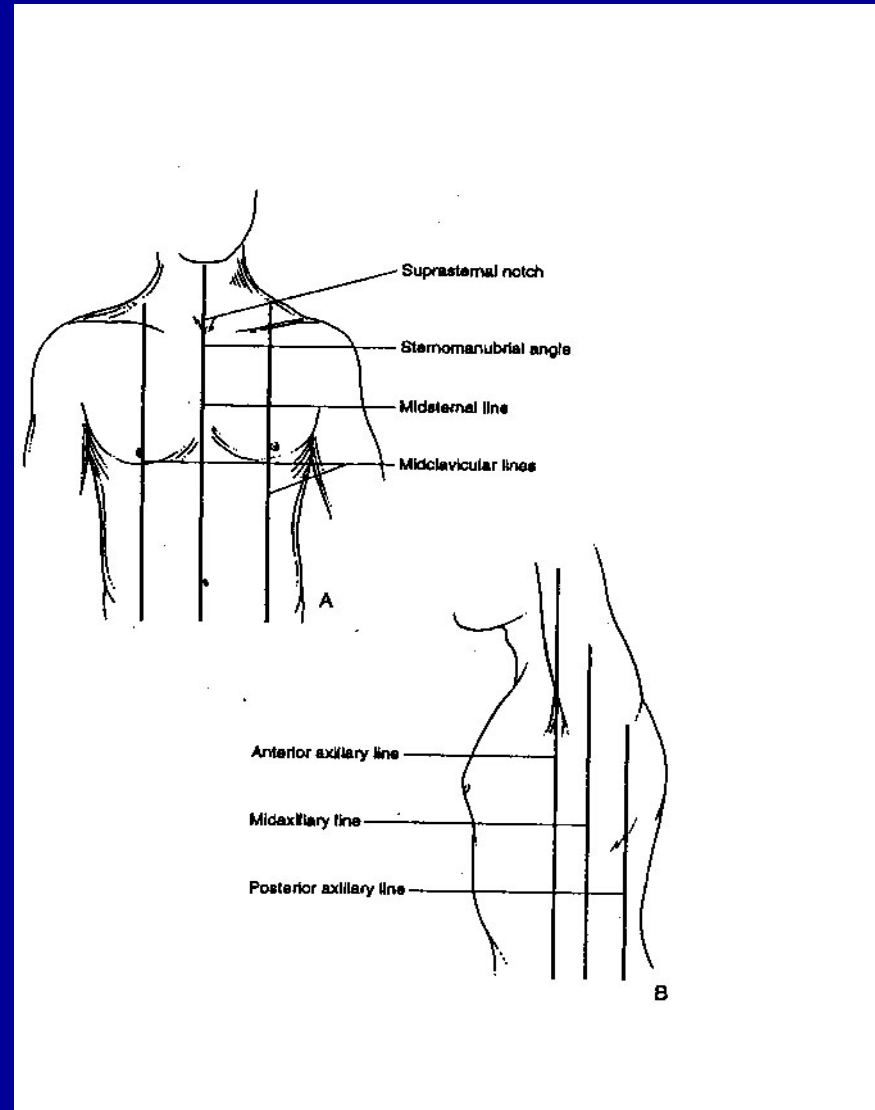

TOPOGRAPHY OF THE BACK

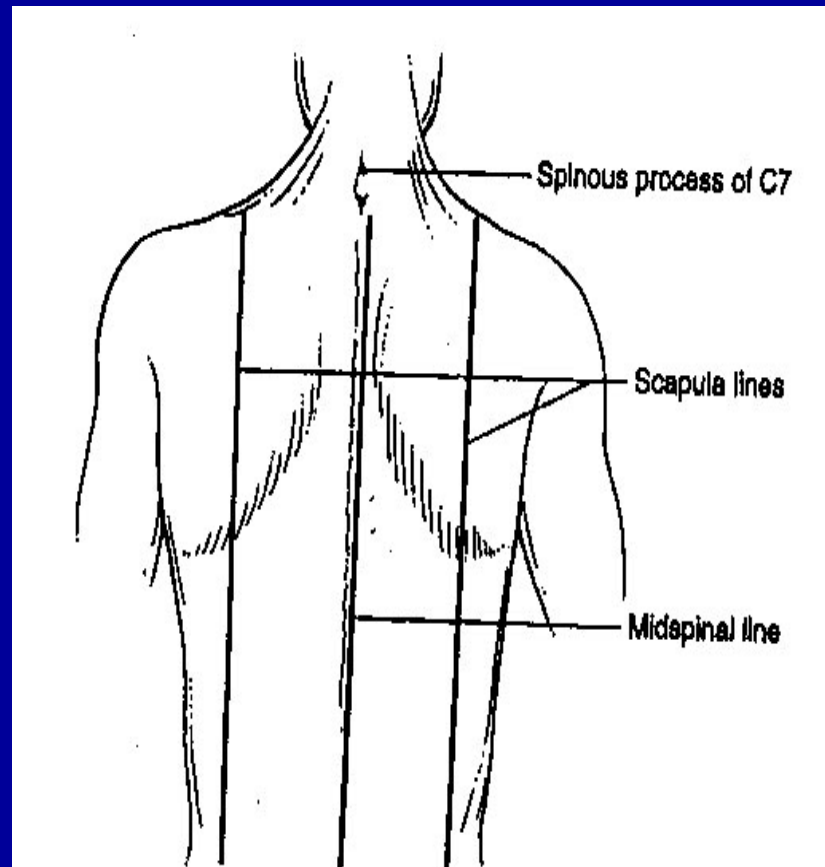

LOOK AT THE PATIENT

- RESPIRATORY DISTRESS
- ANXIOUS
- CLUTCHING
- ACCESSORY MUSCLES
- CYANOSIS
- GASPING
- STRIDOR
- CLUBBING



TYPES OF BODY HABITUS



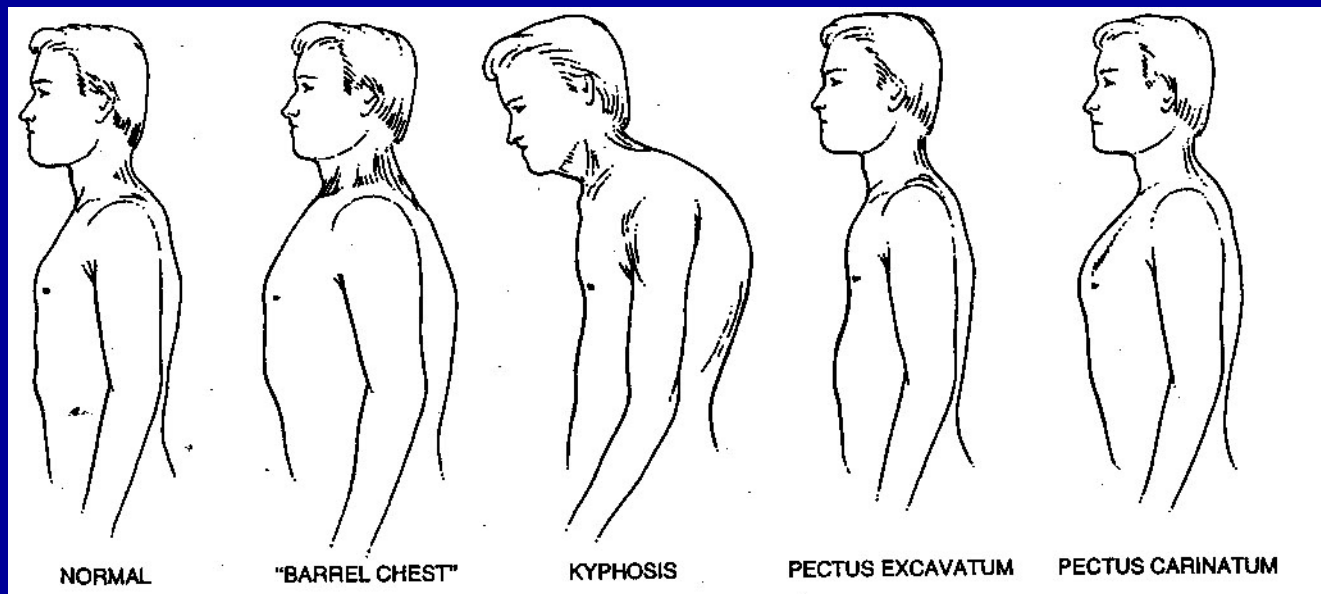

WHAT IS A BARRELL CHEST?

- THORACIC INDEX – RATIO OF THE ANTERIORPOSTERIOR TO LATERAL DIAMETER NORMAL 0.70 – 0.75 IN ADULTS - >0.9 IS CONSIDERED ABNORMAL
- NORMALS - ILLUSION
- COPD

AM J MED 25:13-22,1958

PURSED – LIPS BREATHING

- COPD – DECREASES DYSPNEA
- DECREASES RR
- INCREASES TIDAL VOLUME
- DECREASES WORK OF BREATHING

CHEST 101:75-78, 1992

WHITE NOISE (NOISY BREATHING)

- THIS NOISE CAN BE HEARD AT THE BEDSIDE WITHOUT THE STETHOSCOPE
- LACKS A MUSICAL PITCH
- AIR TURBULENCE CAUSED BY NARROWED AIRWAYS
- CHRONIC BRONCHITIS

CHEST 73:399-412, 1978

RESPIRATORY ALTERNANS

- NORMALLY BOTH CHEST AND ABDOMEN RISE DURING INSPIRATION
- PARADOXICAL RESPIRATION IMPLIES THAT DURING INSPIRATION THE CHEST RISES AND THE ABDOMEN COLLAPSES
- IMPENDING MUSCLE FATIGUE

DO NOT FORGET THE TRACHEA

- TRACHEAL DEVIATION
- AUSCULTATE - STRIDOR
- TRACHEAL TUG (OLIVERS SIGN) – DOWNWARD DISPLACEMENT OF THE CRICOID CARTILAGE WITH VENTRICULAR CONTRACTION – OBSERVED IN PATIENTS WITH AN AORTIC ARCH ANEURYSM
- TRACHEAL TUG (CAMPBELL'S SIGN) – DOWNWARD DISPLACEMENT OF THE THYROID CARTILAGE DURING INSPIRATION – SEEN IN PATIENTS WITH COPD

ABNORMAL BREATHING PATTERNS



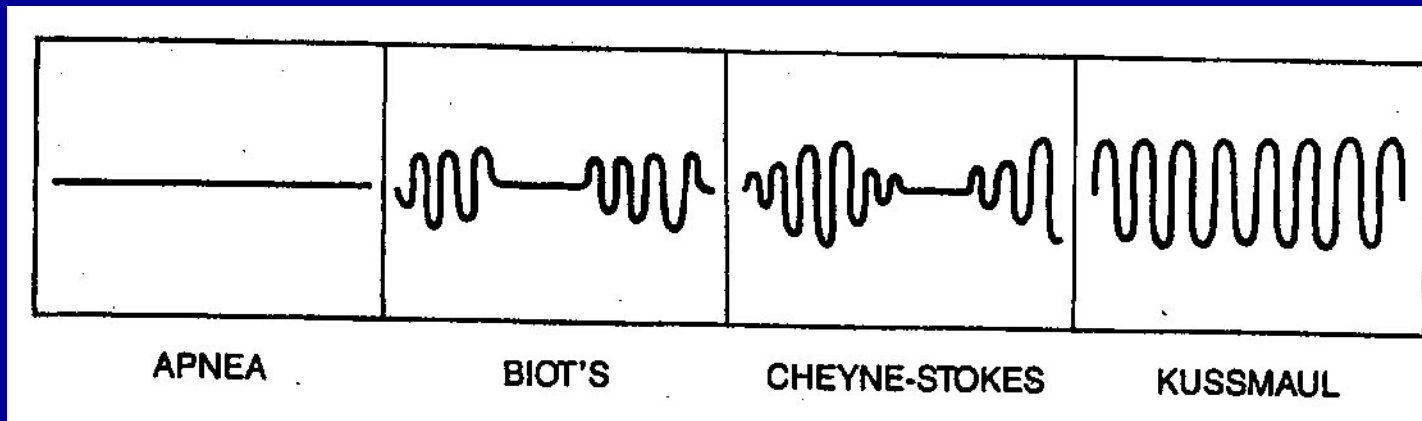

APNEA - CARDIAC ARREST

BIOTS – INCREASED INTRACRANIAL PRESSURE – DRUGS- MEDULLA

CHEYNE STOKES – CONGESTIVE HEART FAILURE – DRUGS – CEREBRAL

KUSSMAULS – METABOLIC ACIDOSIS

HOOVERS SIGN

- COPD
- IN COPD THE DIAPHRAGM MAY BE FLATTENED, DURING THE INSPIRATORY PHASE OF A BREATH THE RIBS ARE PULLED INWARD AND MEDIALY RATHER THAN OUTWARD AND LATERALLY

THORACIC EXPANSION

- ASYMETRY IN EXPANSION OF THE THORAX CAN BE DETECTED DURING INSPECTION OF THE CHEST
- DURING PROMPTED INHALATION OBSERVE THE MOVEMENT OF THE THORAX
- PLEURAL EFFUSION, PNEUMOTHORAX



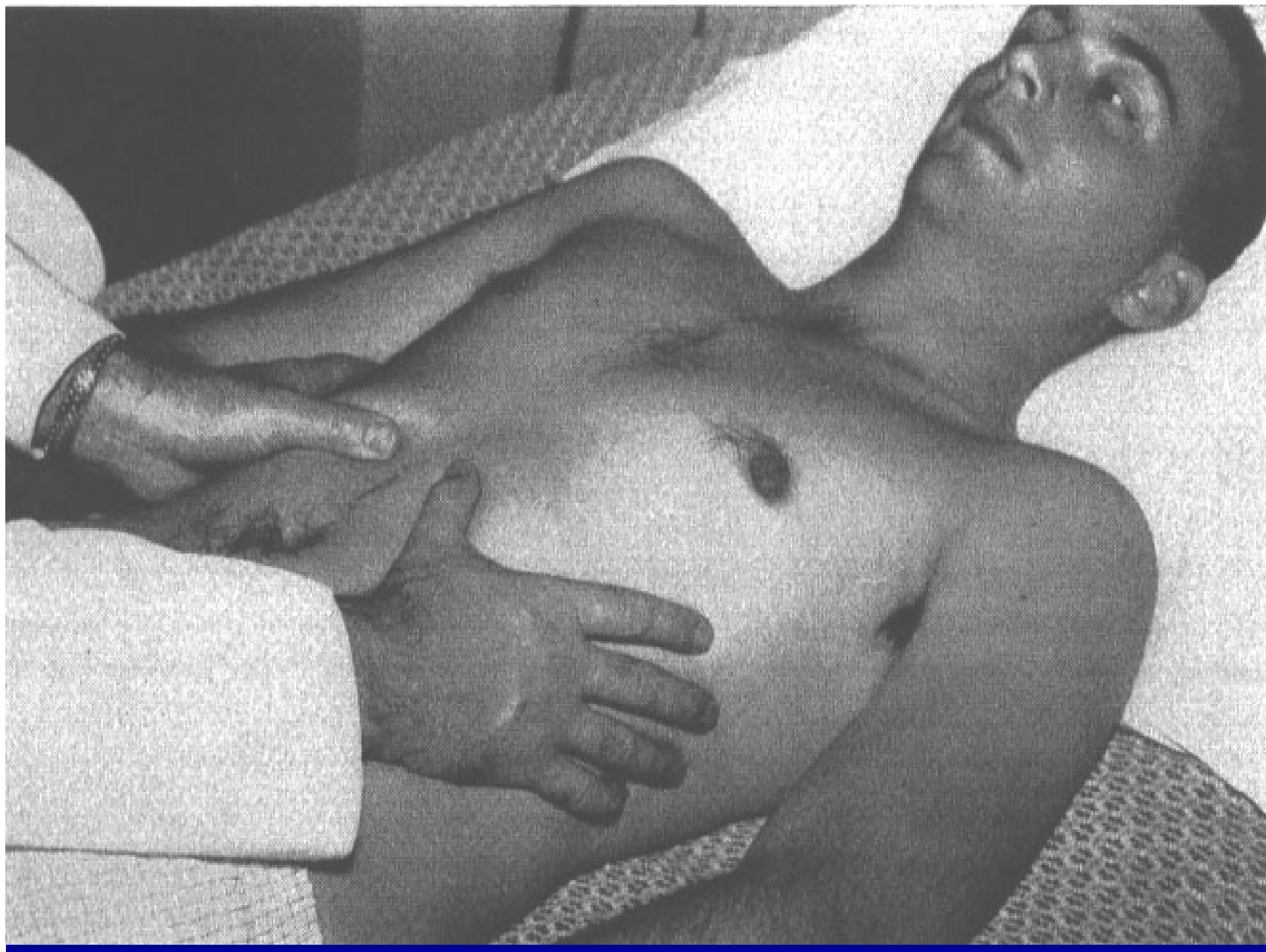

COPD

PINK PUFFERS

BLUE BLOATERS

DAHL'S SIGN
NICOTINE STAINS
SMOKERS FACE



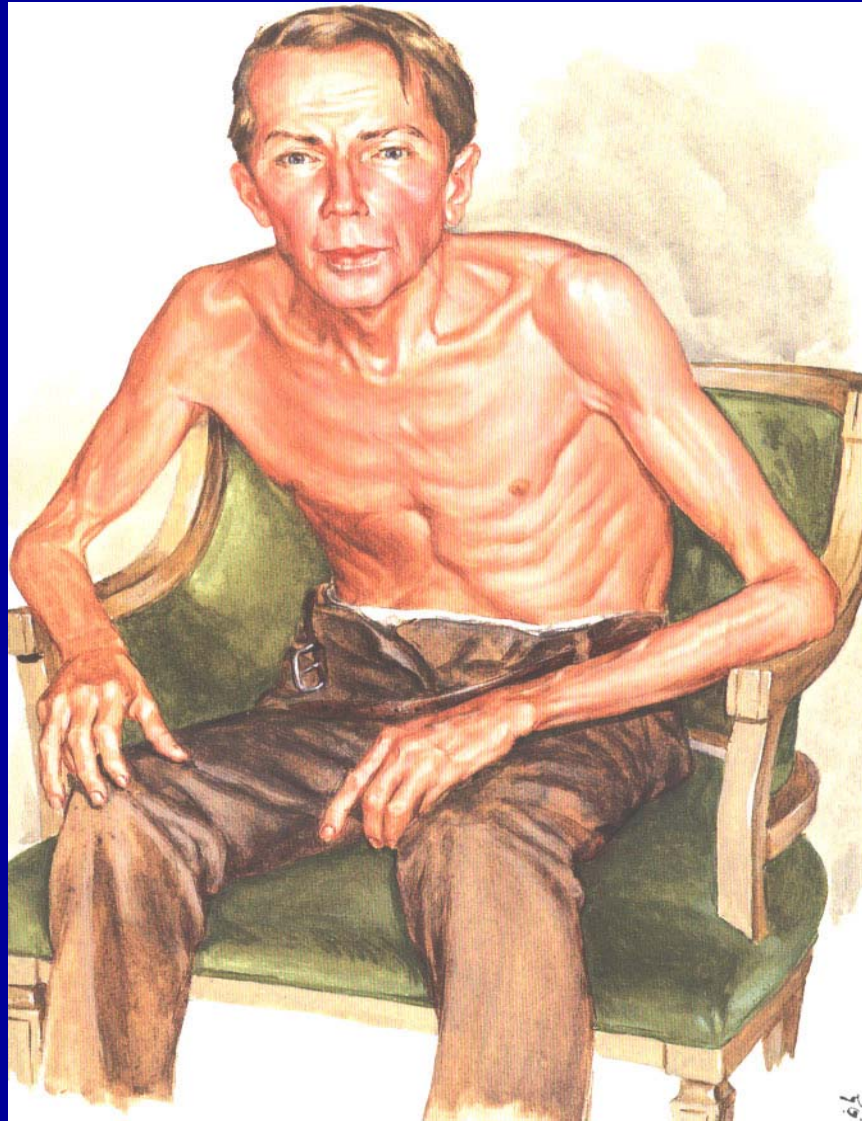

THORAX 38:595-600, 1983



BLUE BLOATER

PALPATION

- FEELING WITH THE HAND – FINGERTIPS
- TEXTURES
- DIMENSIONS
- CONSISTENCY
- TEMPERATURE
- EVENTS

PERCUSSION

TWO TECHNIQUES

- DIRECT – BLOW LANDS DIRECTLY ON THE CHEST
- INDIRECT – PLESSIMETER - USUALLY THE MIDDLE FINGER

THREE TYPES

- COMPARATIVE
- TOPOGRAPHIC
- AUSCULATORY

DISEASE A MONTH 41:643-692,1995

METHODS OF PERCUSSION



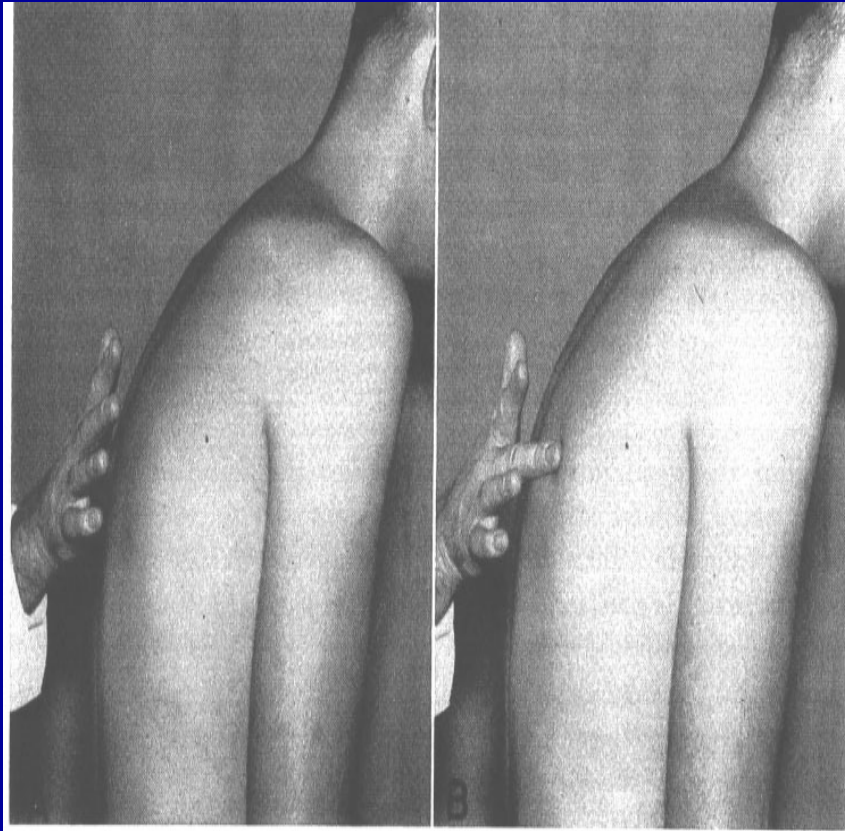

DIRECT



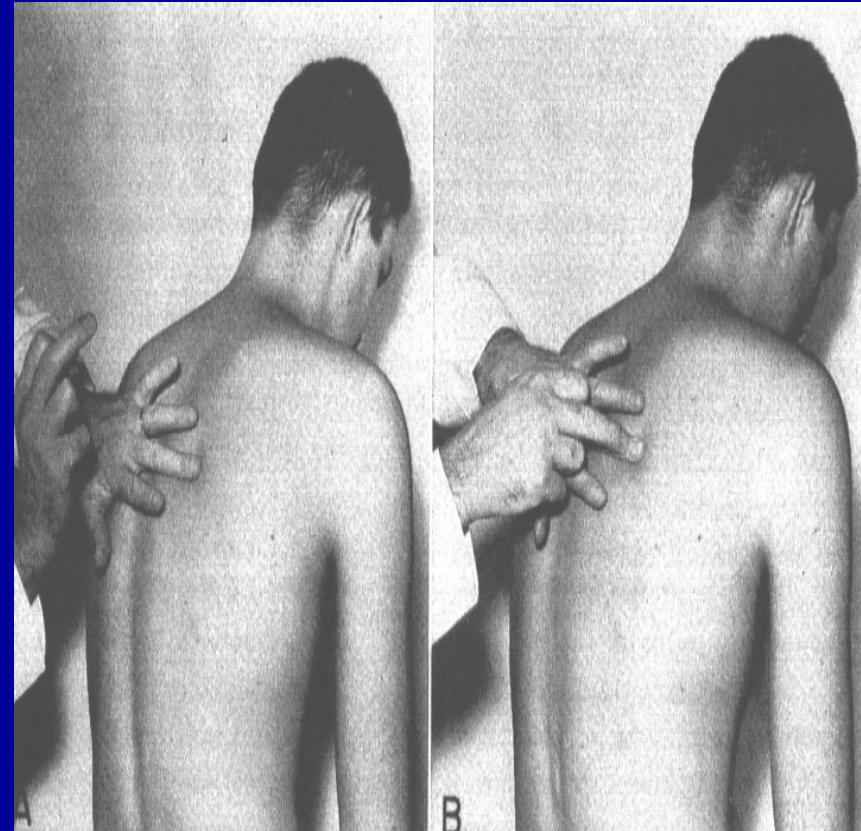

INDIRECT

PERCUSSION SOUNDS

- TYMPANY – HEARD OVER THE ABDOMEN
- RESONANCE – HEARD OVER NORMAL LUNG
- DULLNESS – HEARD OVER LIVER OR THIGH

AUSCULTATORY PERCUSSION

METHOD

THE STETHOSCOPE IS PLACED OVER THE POSTERIOR CHEST WALL, THE CLINICIAN THEN TAPS LIGHTLY OVER THE MANUBRIUM, EQUIVALENT SOUNDS SHOULD BE HEARD OVER CORRESPONDING AREAS OF THE LUNG. ASYMETRY SUGGESTS DISEASE.

AUSCULTATORY PERCUSSION



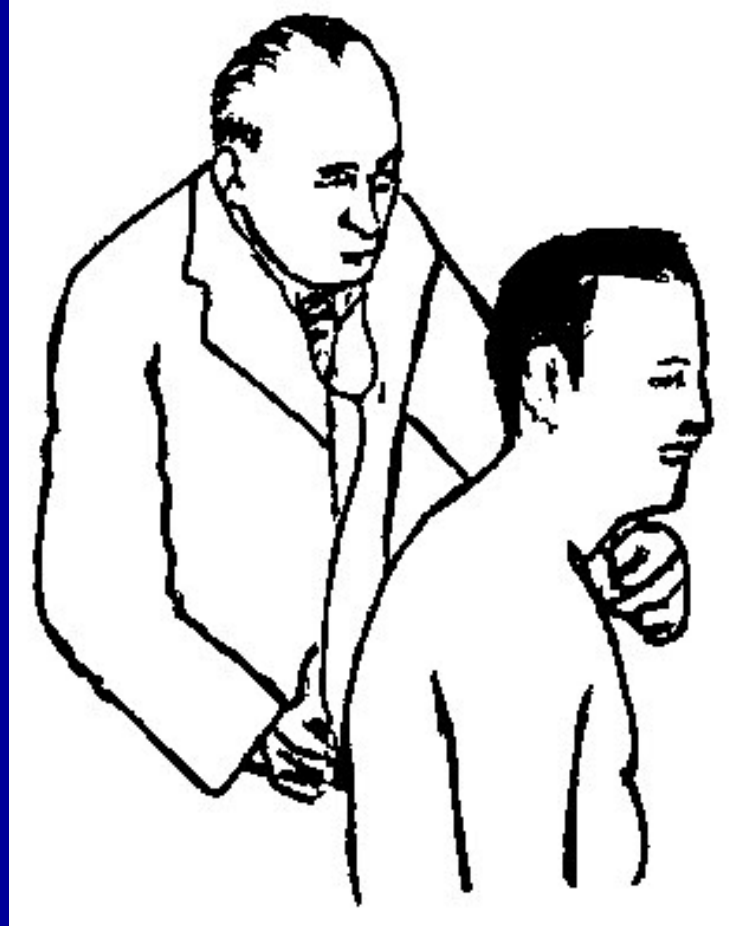

MANGIONE *PHYSICAL DIAGNOSIS SECRETS* 2000

TOPOGRAPHIC PERCUSSION



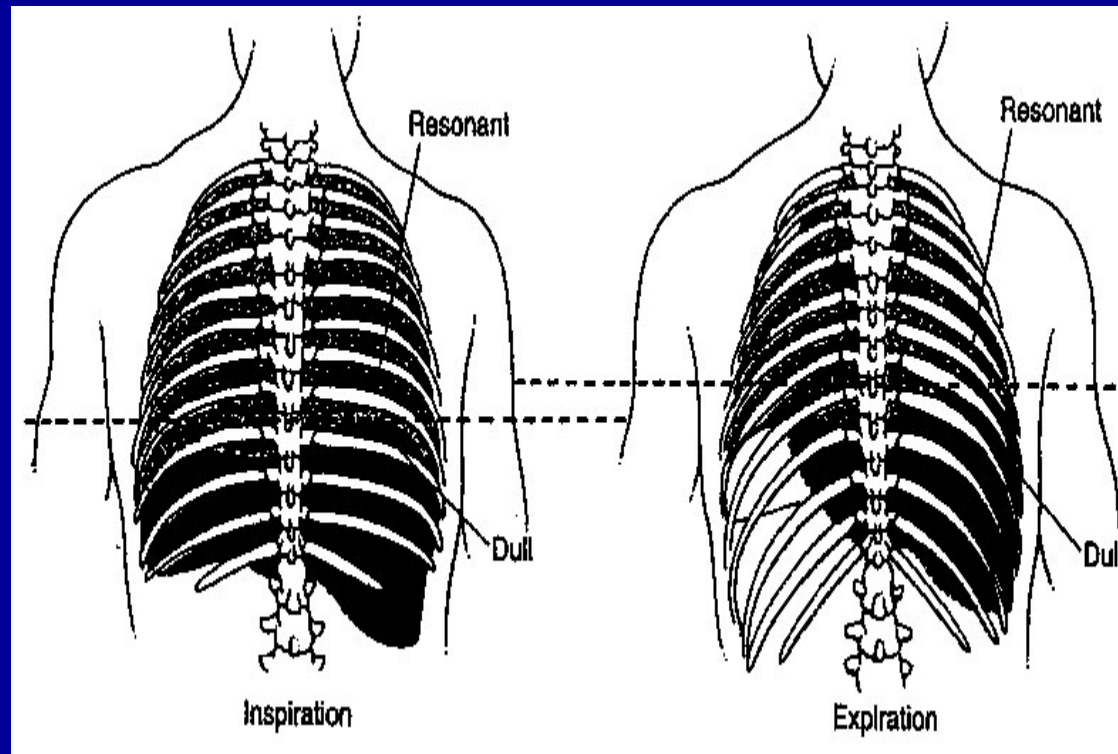

METHOD

TRANSITION POINT BETWEEN DULLNESS AND
RESONANCE AT FULL INSPIRATION AND
EXPIRATION

DIAPHRAGMATIC EXCURSION IS THE DISTANCE
BETWEEN THESE TWO POINTS

NORMAL 3 – 6 CM

LONG FORGOTTEN PERCUSSION TERMS

- SKODAIC RESONANCE – HYPERRESONANT SOUND GENERATED BY PERCUSSION OF THE CHEST ABOVE A PLEURAL EFFUSION
- GROCCO'S TRIANGLE – RIGHT - ANGLED TRIANGLE OF DULLNESS FOUND OVER THE POSTERIOR REGION OF THE CHEST OPPOSITE A LARGE PLEURAL EFFUSION

DISEASE A MONTH 41:643-692, 1995

GROCCO'S TRIANGLE



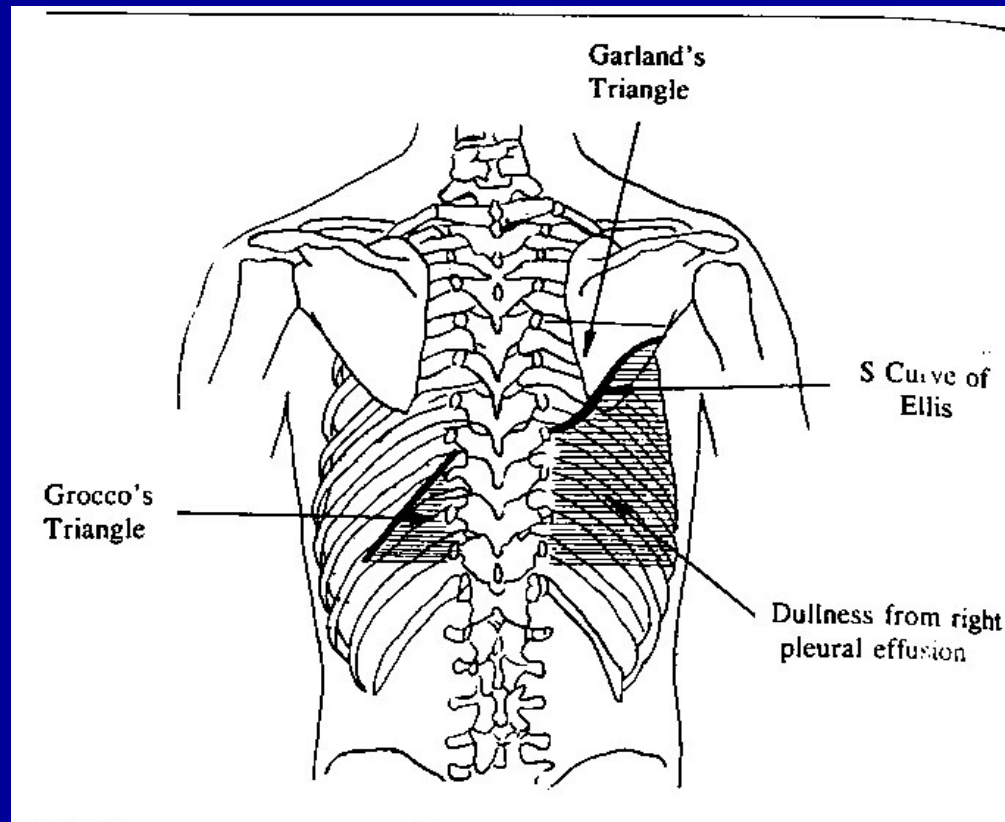

MAIN SYMPTOMS OF PULMONARY DISEASE

- COUGH
- DYSPNEA
- HEMOPTYSIS
- CHEST PAIN – PLEURITIC
- WHEEZING
- CYANOSIS
- SPUTUM PRODUCTION

WHAT QUESTIONS SHOULD BE ASKED WHEN PRESENTED WITH A SPECIFIC SYMPTOM? *COUGH*

- QUALITY
- QUANTITY
- CHRONOLOGY
- SETTING
- AGGRAVATING FACTORS
- ALLEVIATING FACTORS
- ASSOCIATED MANIFESTATIONS
- LOCATION

ALWAYS DESCRIBE THE COUGH

- PRODUCTIVE – NONPRODUCTIVE
- ACUTE – CHRONIC
- TIME OF DAY
- PRECIPITANTS – RELIEF
- BLOODY – NON BLOODY
- BARKING – HACKY

WHEEZING

- ASTHMA
- BRONCHITIS
- VOCAL CORD DYSFUNCTION
- FOREIGN BODY ASPIRATION
- INFECTIONS – CROUP
LARYNGITIS
- CONGESTIVE HEART FAILURE
- COPD
- FORCED EXPIRATION IN NORMAL SUBJECTS
- CYSTIC FIBROSIS

NOT ALL THAT WHEEZES IS ASTHMA

THE NUMEROUS ETIOLOGIES OF CHEST PAIN

- PLEURITIC – PARIETAL PLEURA – SHARP STABBING – INSPIRATION
- ESOPHAGEAL – REFLUX
- CARDIAC – MYOCARDIAL INFARCTION
- GALL BLADDER – CHOLECYSTITIS
- CHEST WALL – COSTOCHONDRITIS
- GREAT VESSELS – DISSECTION
- PULMONARY - PNEUMOTHORAX

THE PNEA'S

- DYSPNEA – SOB - IS NOT THE SAME AS TACHYPNEA - $RR > 25$ BR/MIN
- BRADYPNEA - $RR < 8$ BR/MIN
- PND - PAROXYSMAL NOCTURNAL DYSPNEA
SUDDEN ONSET OF SOB DURING SLEEP
- ORTHOPNEA – SOB LYING FLAT
- PLATYPNEA – SOB SITTING UP AND BETTER LYING FLAT
- TREPOPNEA – SHORTNESS OF BREATH IN ONE LATERAL DECUBITUS POSITION WHICH IS IMPROVED BY TURNING ON THE OPPOSITE SIDE

SPUTUM - WHAT ARE ITS CHARACTERISTICS ?

- YELLOW – GREEN
- RUSTY
- CURRANT JELLY
- PINK – BLOOD TINGED
- FROTHY
- BLOODY
- SMELL – FOUL?

HEMOPTYSIS REQUIRES CAREFUL QUESTIONING

- THIS SYMPTOM USUALLY DENOTES A SERIOUS ILLNESS. TB, TUMOR, BRONCHIECTASIS, PE, CARDIAC DISEASE
- THE PATIENT SHOULD BE QUESTIONED CAREFULLY REGARDING HOW MUCH, FREQUENCY WEIGHT LOSS ETC.

CLUES TO DIFFERENTIATING HEMOPTYSIS FROM HEMATEMESIS

HEMOPTYSIS

COUGH

FROTHY

COLOR- BRIGHT RED

PUS

DYSPNEA

CARDIAC DISEASE

HEMATEMESIS

NAUSEA – VOMITING

NOT FROTHY

COFFEE GROUNDS

FOOD

NAUSEA

GI DISEASE

CYANOSIS

- PERIPHERAL – HANDS, FEET – WARMING DECREASES CYANOSIS – DECREASED CARDIAC OUTPUT
- CENTRAL- LIPS, TONGUE, SUBLINGUAL - RIGHT TO LEFT SHUNTS
- PSEUDOCYANOSIS – BLUE PIGMENTS IN SKIN - AMIODARONE

CRIT CARE NURS 13:66-72, 1993

CLUBBING

- PAINLESS – FINGERNAILS CURVED AND WARM
- ENLARGEMENT OF THE CONNECTIVE TISSUES IN THE TERMINAL PHALANGES OF THE FINGERS > TOES
- HEREDITARY
- DISEASE – INTERSTITIAL FIBROSIS, TUMOR, BRONCHIECTASIS, HEART DISEASE, ENDOCARDITIS
- OCCASIONALLY ASSOCIATED WITH HYPERTROPHIC OSTEOARTHROPATHY

CLUBBING



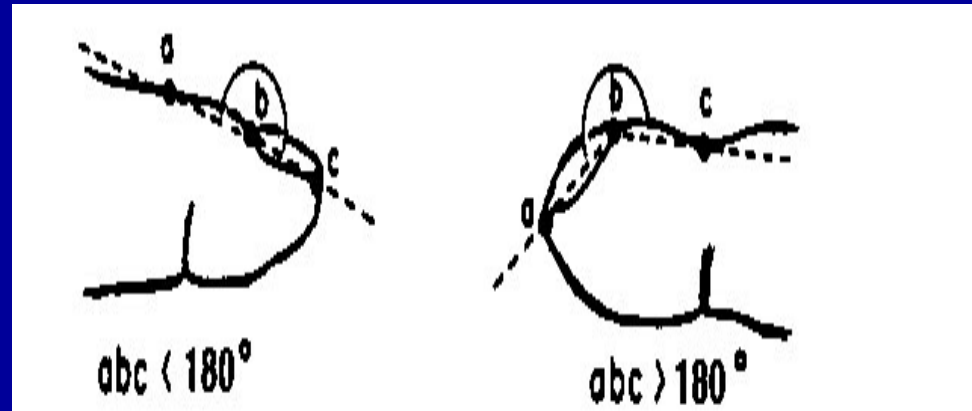

LOVIBOND'S ANGLE – THE ANGLE BETWEEN THE
BASE OF THE NAIL AND SURROUNDING SKIN.

CLIN CHEST MED 8:287-298,1987

CLUBBING



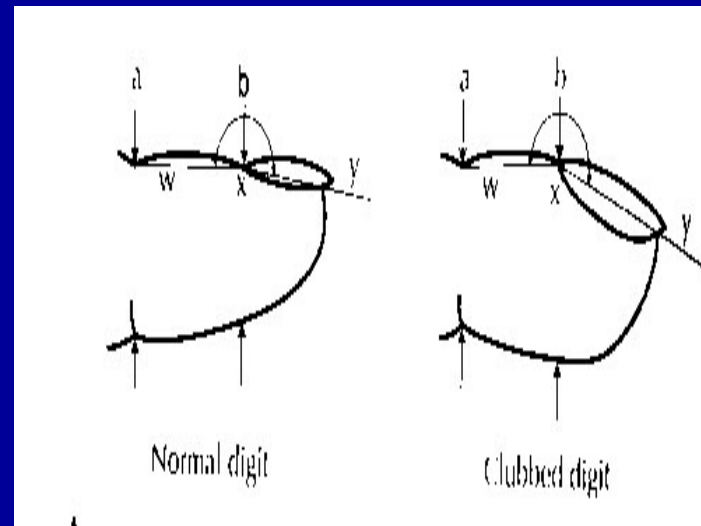

INTERPHALANGEAL DEPTH IS THE RATIO OF THE DIGITS DEPTH MEASURED AT B DIVIDED BY THAT AT A. 0.9 normal 1.2 CLUBBED A RATIO > 1 INDICATES CLUBBING (B-distal phalangeal depth A- interphalangeal joint depth)

HYPONYCHIAL ANGLE IS THE ANGLE W XY. AN ANGLE > 190 DEGREES INDICATES CLUBBING. 185 DEGREES NORMAL – 200 DEGREES CLUBBED

CLUBBING

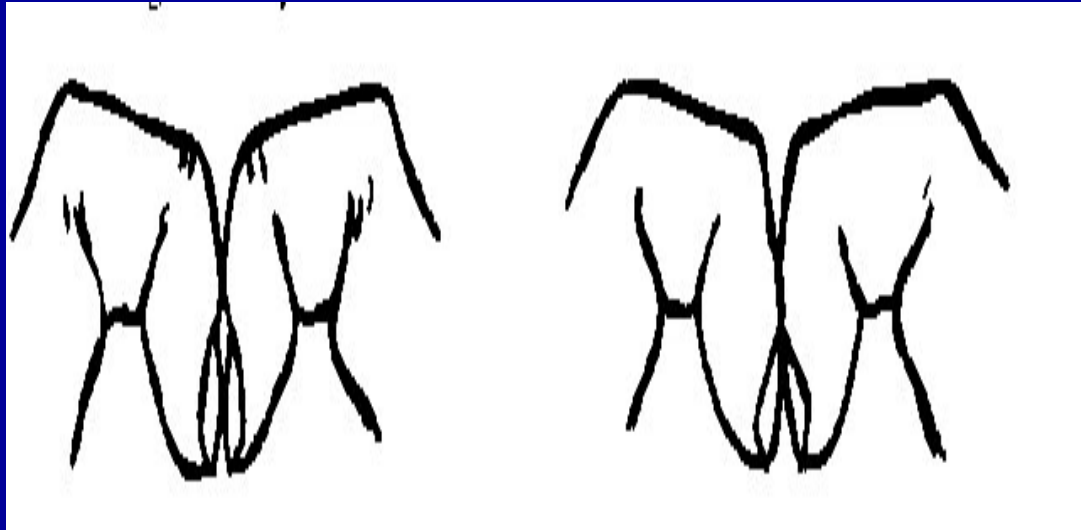

SCHAMROTH'S SIGN – LOSS OF THE SUBUNGUAL ANGLE

CLIN CHEST MED 8:287-298,1987



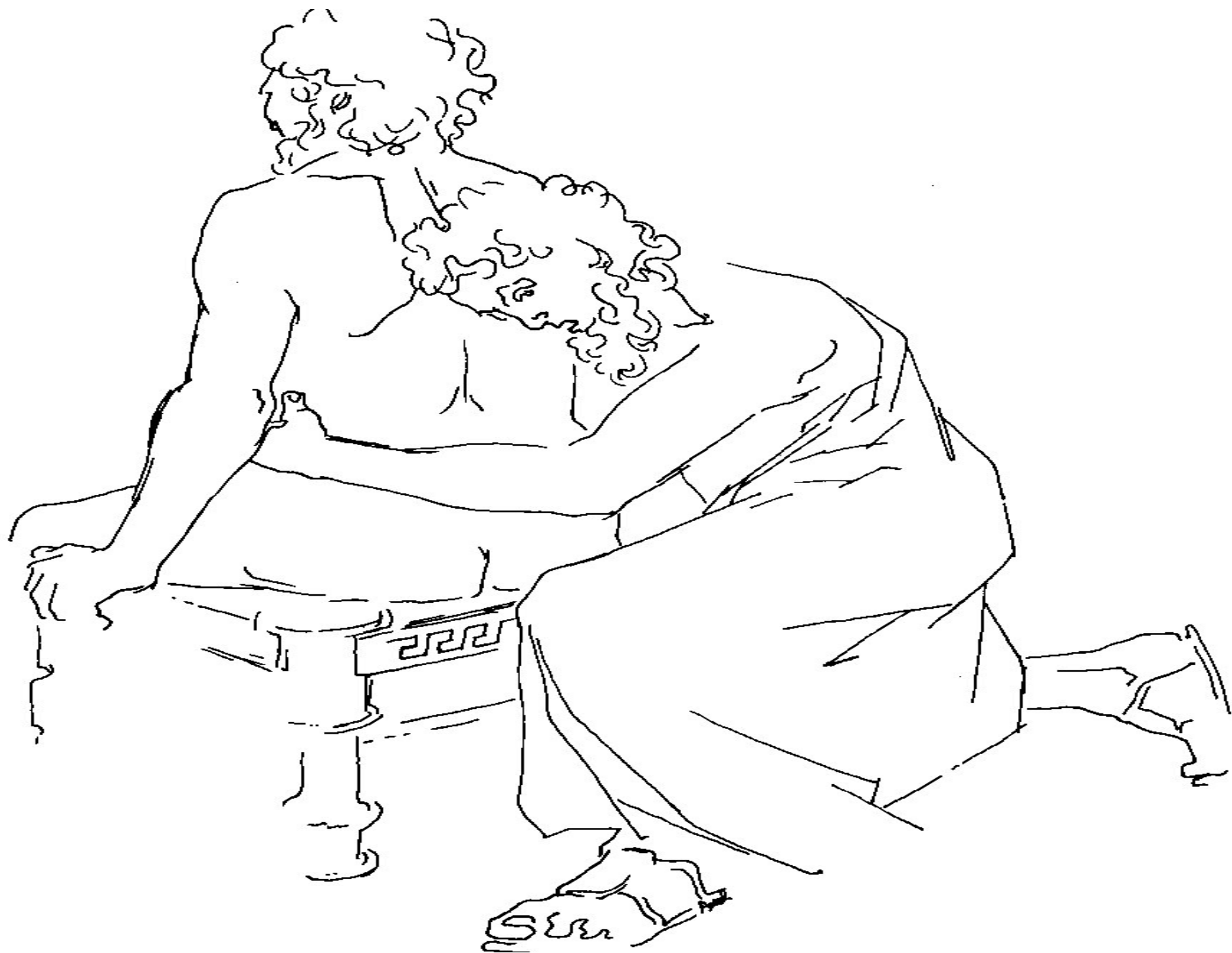

LUNG SOUNDS



BREATH SOUNDS



ADVENTITIOUS

BREATH SOUNDS

- VESICULAR – NORMAL BREATH SOUNDS - SITE OF PRODUCTION THE ALVEOLI
- TRACHEAL – TUBULAR – LIKE BLOWING AIR THROUGH A HOLLOW TUBE – PHYSIOLOGIC
- BRONCHIAL – TUBULAR - *ALWAYS PATHOLOGIC WHEN THEY OCCUR OVER POSTERIOR OR LATERAL CHEST WALL*
- BRONCHOVESICULAR – CHARACTERISTICS OF BOTH VESICULAR AND TUBULAR – DO THEY EXIST?
- ADVENTITIOUS – EXTRA SOUNDS

BREATH SOUNDS

TIMING



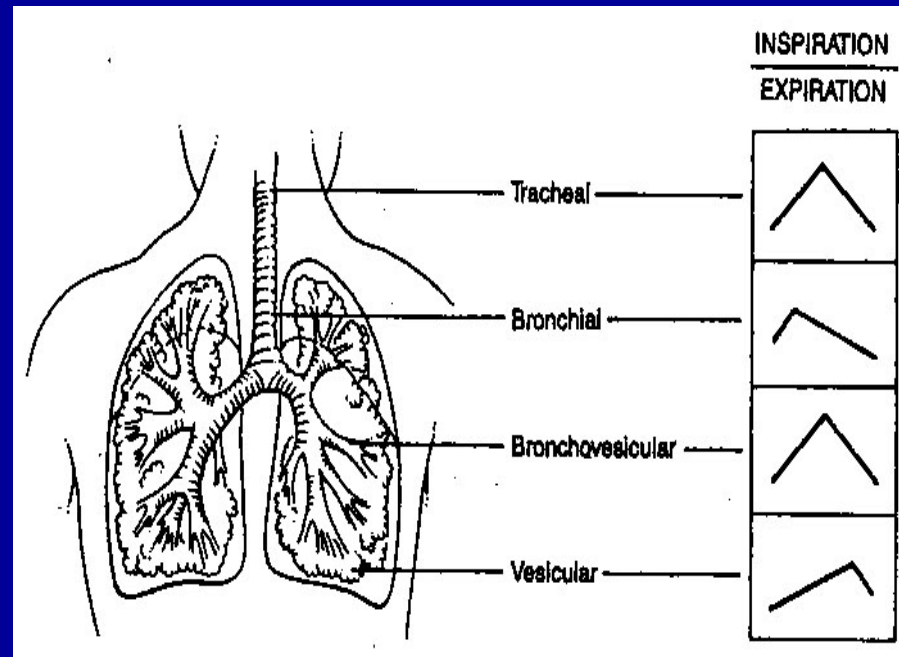

CHARACTERISTIC	TRACHEAL	BRONCHIAL	BV	VESICULAR
INTENSITY	VERY LOUD	LOUD	MODERATE	LOW
I:E RATIO	1:1	1:3	1:1	3:1

ADVENTITIOUS SOUNDS

- THESE ARE SOUNDS HEARD DURING AUSCULTATION OTHER THAN BREATH SOUNDS OR VOCAL RESONANCE
- NOMENCLATURE – HAS BEEN CONFUSING
- CRACKLES – DISCONTINUOUS SOUNDS
- WHEEZES AND RHONCHI – CONTINUOUS SOUNDS

ATS NEWS 3:5-6,1977

SEMIN RESPIR MED 6:210-219,1985

ADVENTITIOUS LUNG SOUNDS (BRUITS ETRANGERS – FOREIGN SOUNDS)

- WHEEZE – HIGH PITCHED
- RHONCHI – LOW PITCHED
- CRACKLE ↔ RALES - HAIR
VELCRO (FINE – COARSE)
- PLEURAL RUBS – CREAKING LEATHER
- STRIDOR

CRACKLES

EARLY AND MID INSPIRATORY	LATE INSPIRATORY
COARSE	FINE
LOW PITCHED	HIGH PITCHED
CLEAR WITH COUGHING	DO NOT CLEAR WITH COUGHING
SCANTY	PROFUSE
GRAVITY IN DEPENDENT	GRAVITY DEPENDENT
TRANSMITTED TO THE MOUTH	POORLY TRANSMITTED TO THE MOUTH
ASSOCIATED WITH OBSTRUCTION	ASSOCIATED WITH RESTRICTION
BRONCHITIS- BRONCHIECTASIS	INTERSTITIAL FIBROSIS - INTERSTITIAL EDEMA

FREMITUS = VIBRATION

TACTILE FREMITUS

- A THRILL OR VIBRATION WHICH IS FELT ON THE CLINICIANS HAND WHILE RESTING IT ON THE PATIENTS CHEST WALL AT THE SAME TIME THE PATIENT SPEAKS. 99 – 1-2-3
- SYMMETRY MAY BE SEEN IN NORMALS
- ASYMMETRY – IS ABNORMAL



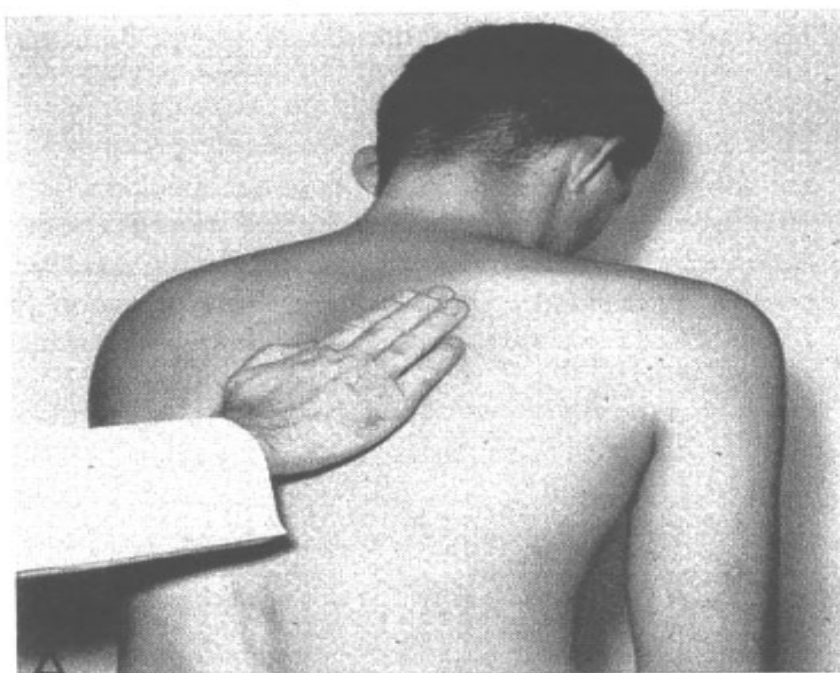

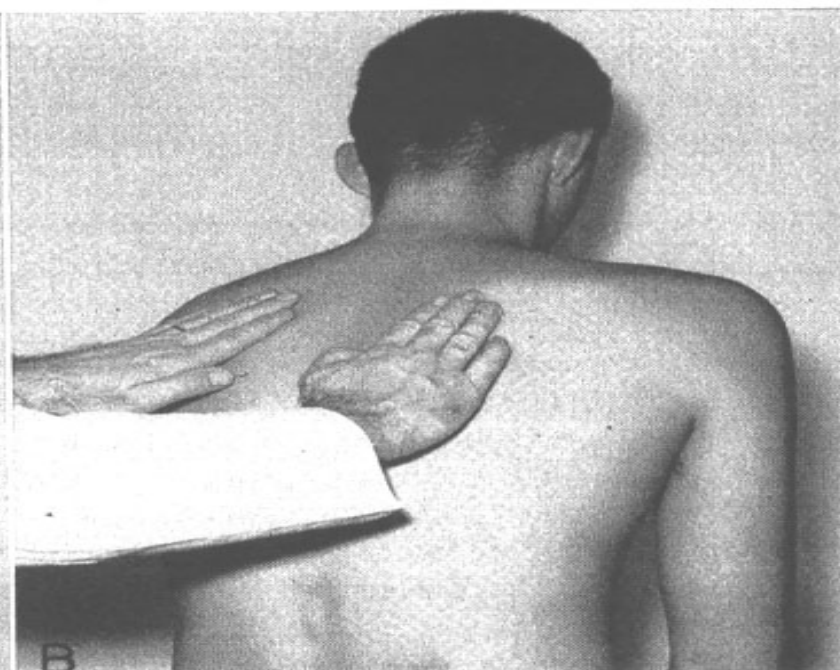

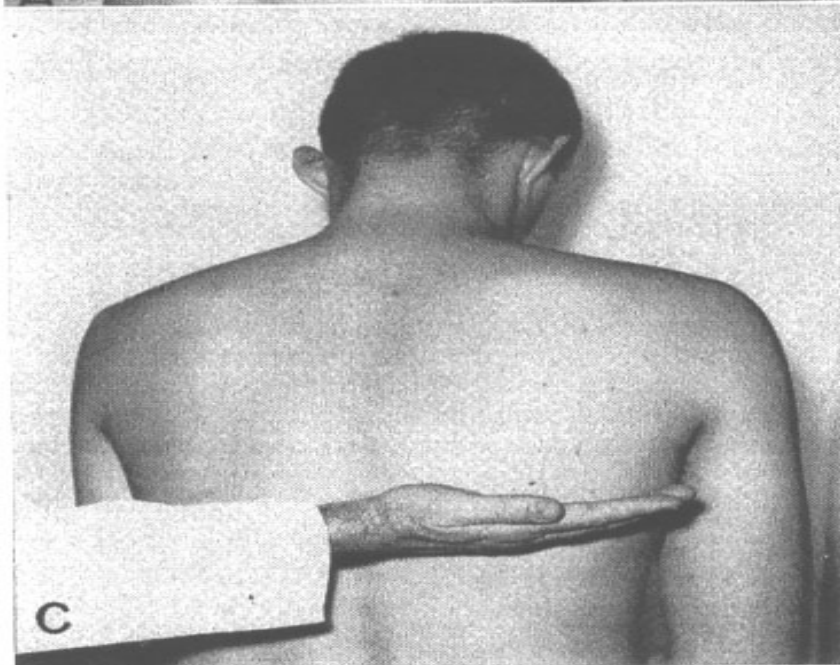

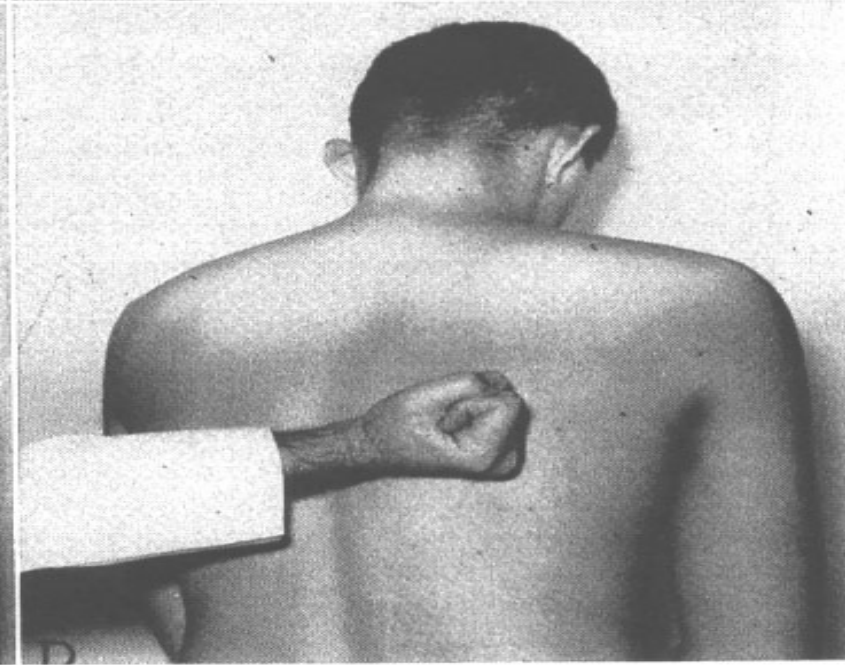

TACTILE FREMITUS

INCREASED

- PNEUMONIA

DECREASED

- PNEUMOTHORAX
- PLEURAL EFFUSION
- COPD
- FAT

VOCAL FREMITUS

- THE PATIENTS VOICE IS HEARD THROUGH A STETHOSCOPE PLACED ON THE PATIENTS CHEST – NORMALLY THE SOUNDS ARE INDISTINCT
- ABNORMALITIES – BRONCHOPHONY, PECTORILOQUY, EGOPHONY
- CONSOLIDATION

VOCAL FREMITUS

- BRONCHOPHONY – SOUND OF THE BRONCHI – SOUND MUCH LOUDER THAN NORMAL - WORDS INDISTINCT
- PECTORILOQUY – VOICE OF THE CHEST – WHISPER – WORDS INDISTINCT
- EGOPHONY – VOICE OF THE GOAT – BLEATING - E – A CHANGES – COMPARE SIDE TO SIDE
- REMEMBER - ALL SUGGEST **CONSOLIDATION** OF THE LUNG

PUTTING IT ALL TOGETHER

- PNEUMONIA
- PNEUMOTHORAX
- PLEURAL EFFUSION
- ASTHMA

PNEUMONIA



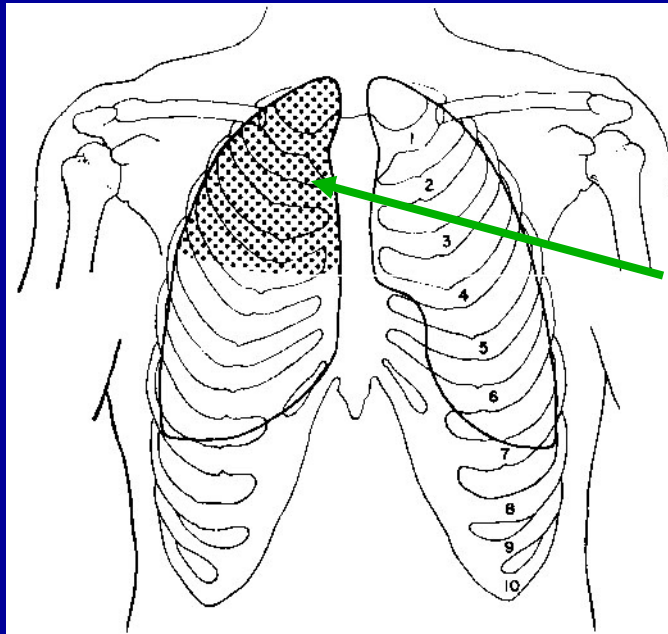

PNEUMONIA



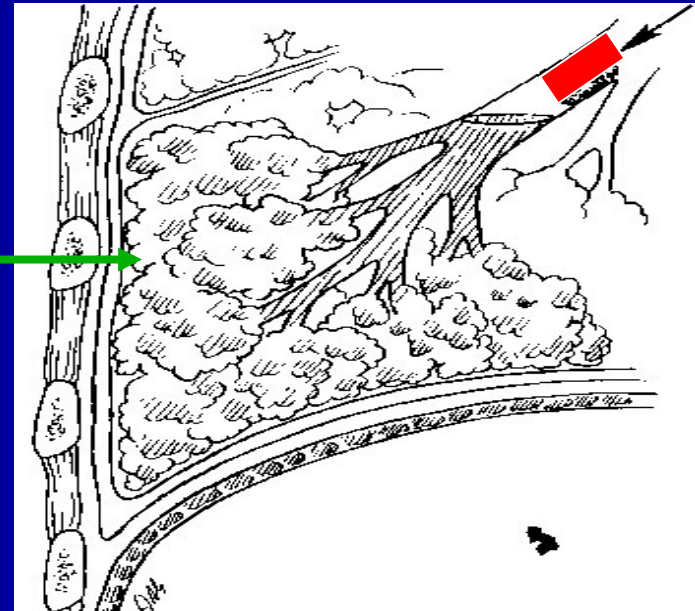

INSPECTION – SPLINTING

PALPATION – INCREASED FREMITUS

PERCUSSION – DULL

AUSCULTATION – BRONCHIAL BREATH
SOUNDS, CRACKLES, EGOPHONY,
PECTORILOQUY, RHONCHI

ENDOBONCHIAL **OBSTRUCTION**
MAY MASK THE USUAL PHYSICAL
FINDINGS OF PNEUMONIA

PLEURAL EFFUSION

PLEURAL EFFUSION



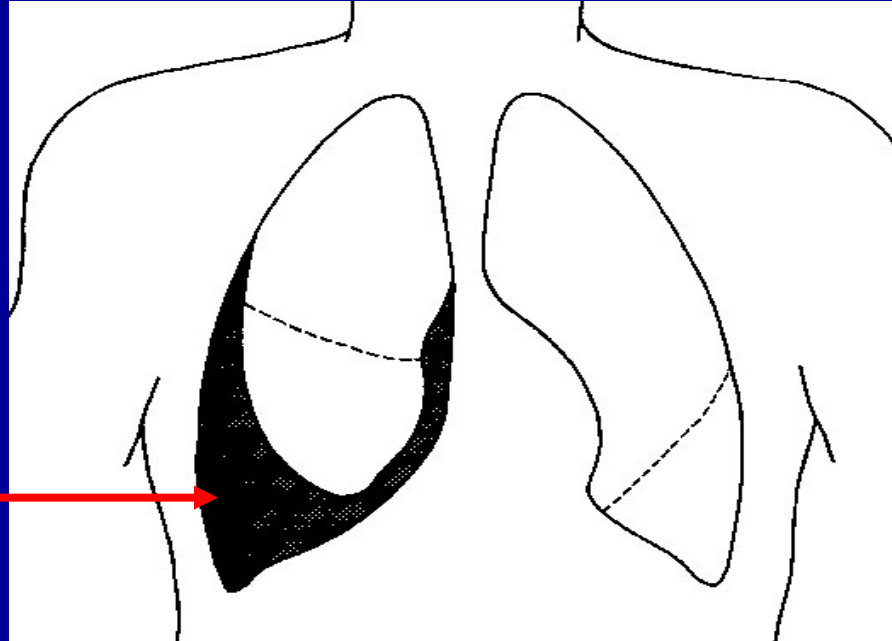

INSPECTION – LAG AFFECTED SIDE

PALPATION – ABSENT FREMITUS

PERCUSSION – FLAT, DULL

AUSCULTATION – ABSENT OVER EFFUSION,
BRONCHIAL IMMEDIATELY ABOVE
EFFUSION, RUB OCCASIONALLY

PNEUMOTHORAX

PNEUMOTHORAX



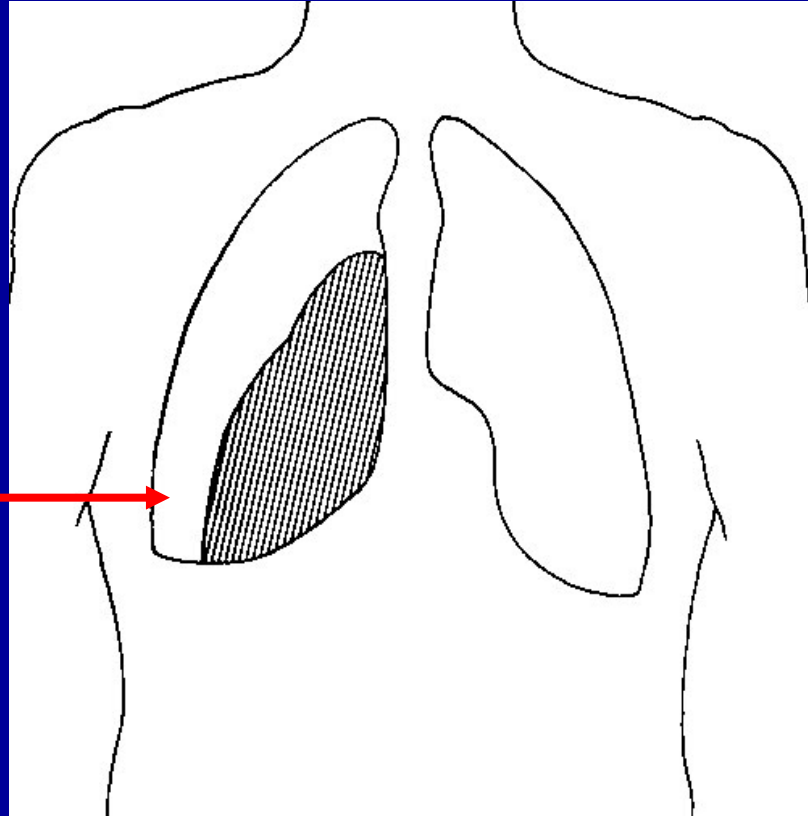

INSPECTION – LAG AFFECTED SIDE

PALPATION – ABSENT FREMITUS

PERCUSSION – TYMPANIC

AUSCULTATION – ABSENT BREATH
SOUNDS

ASTHMA



INSPECTION – ACCESSORY MUSCLES,
UNCOMFORTABLE

PALPATION – DECREASED FREMITUS

PERCUSSION – HYPERRESONANCE

AUSCULTATION – PROLONGED
INSPIRATORY AND EXPIRATORY
WHEEZES

