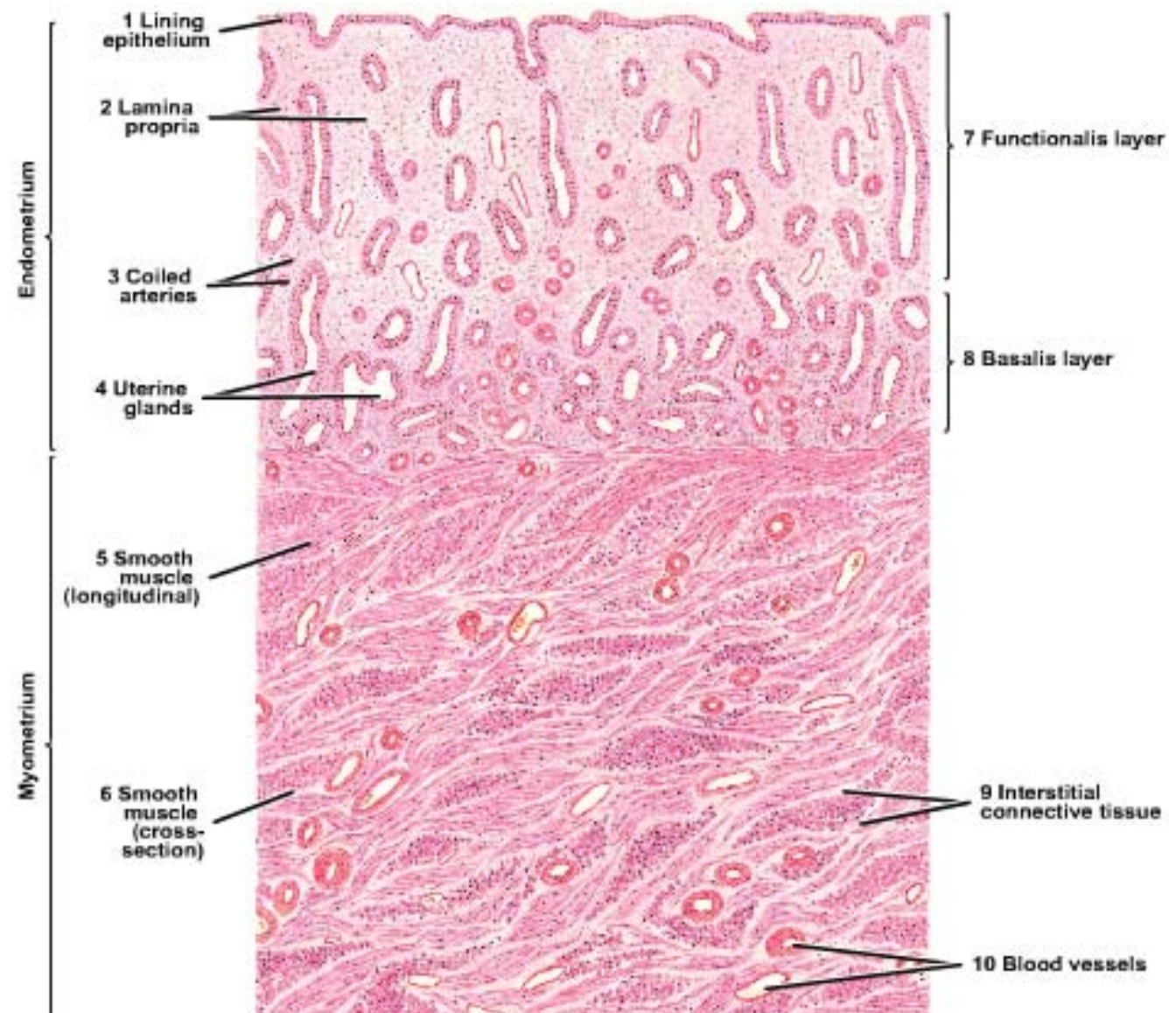
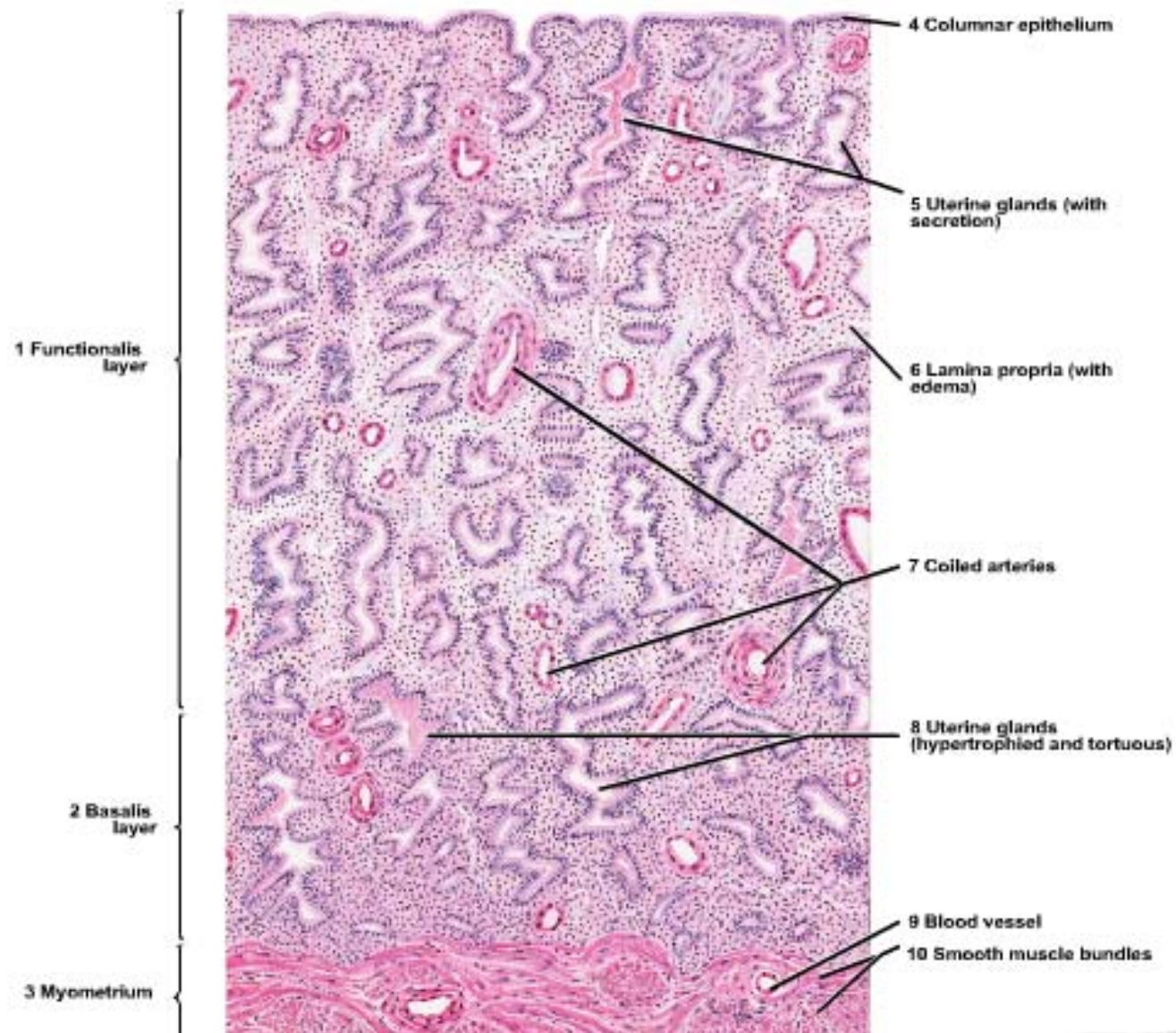
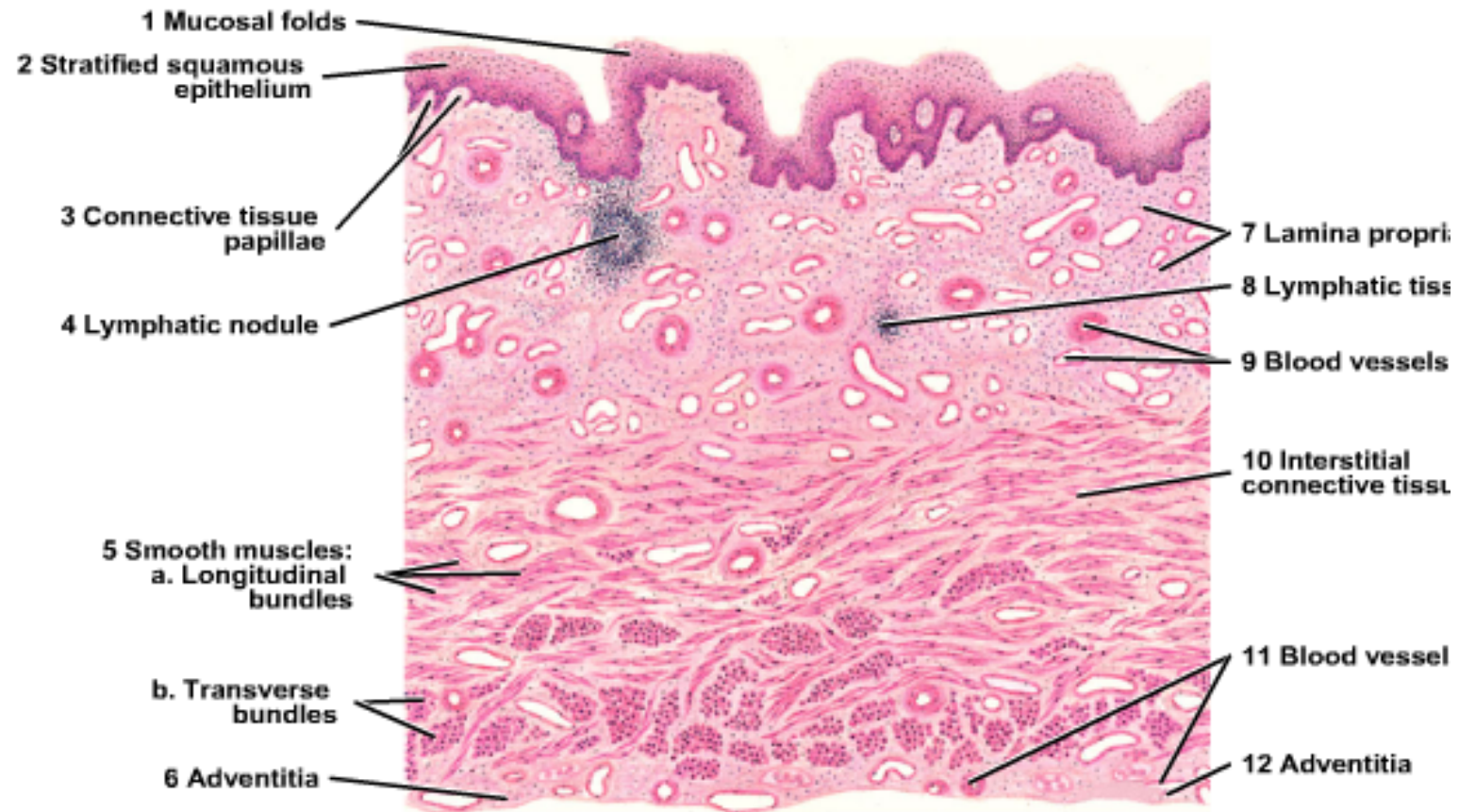








**1 Stratified squamous
nonkeratinized
epithelium**

2 Lamina propria

3 Lymphocyt

4 Blood vess

