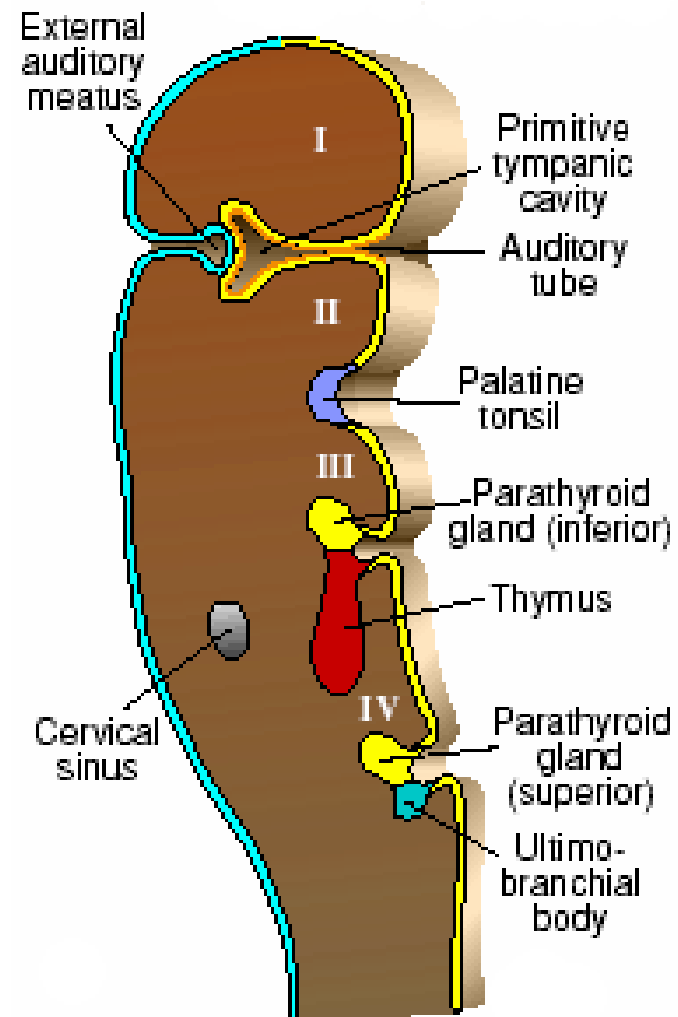
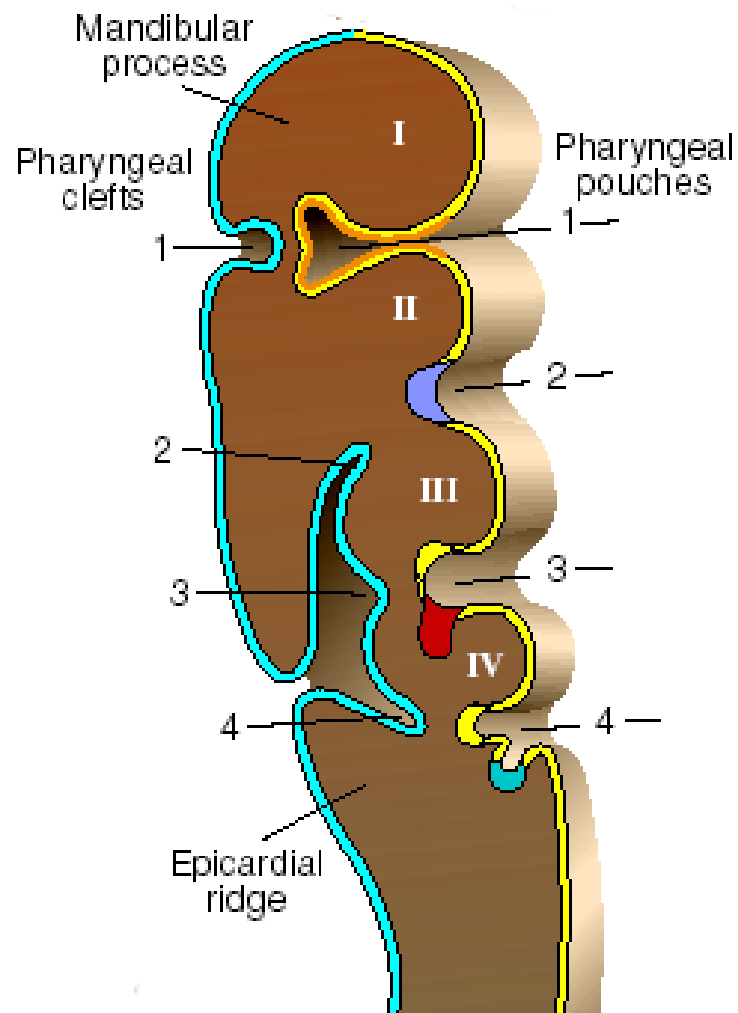
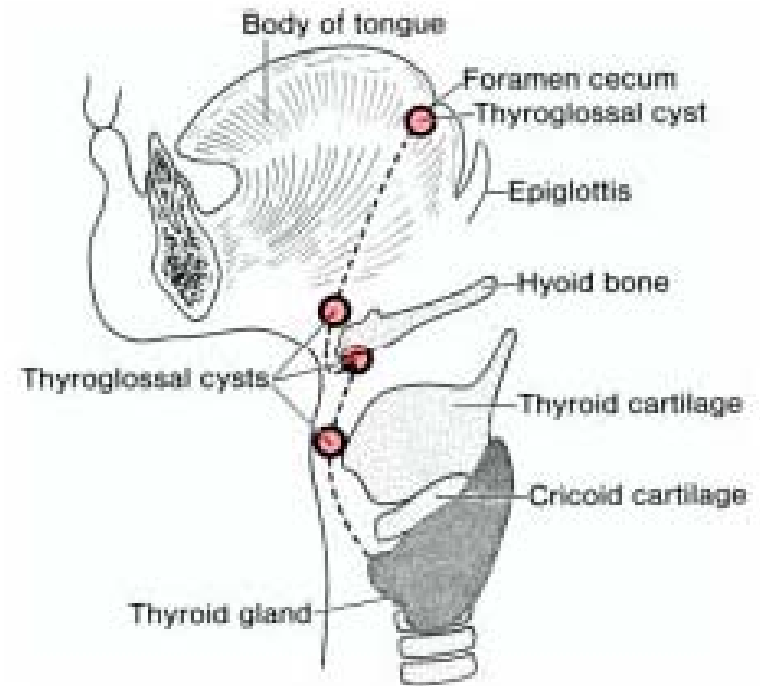
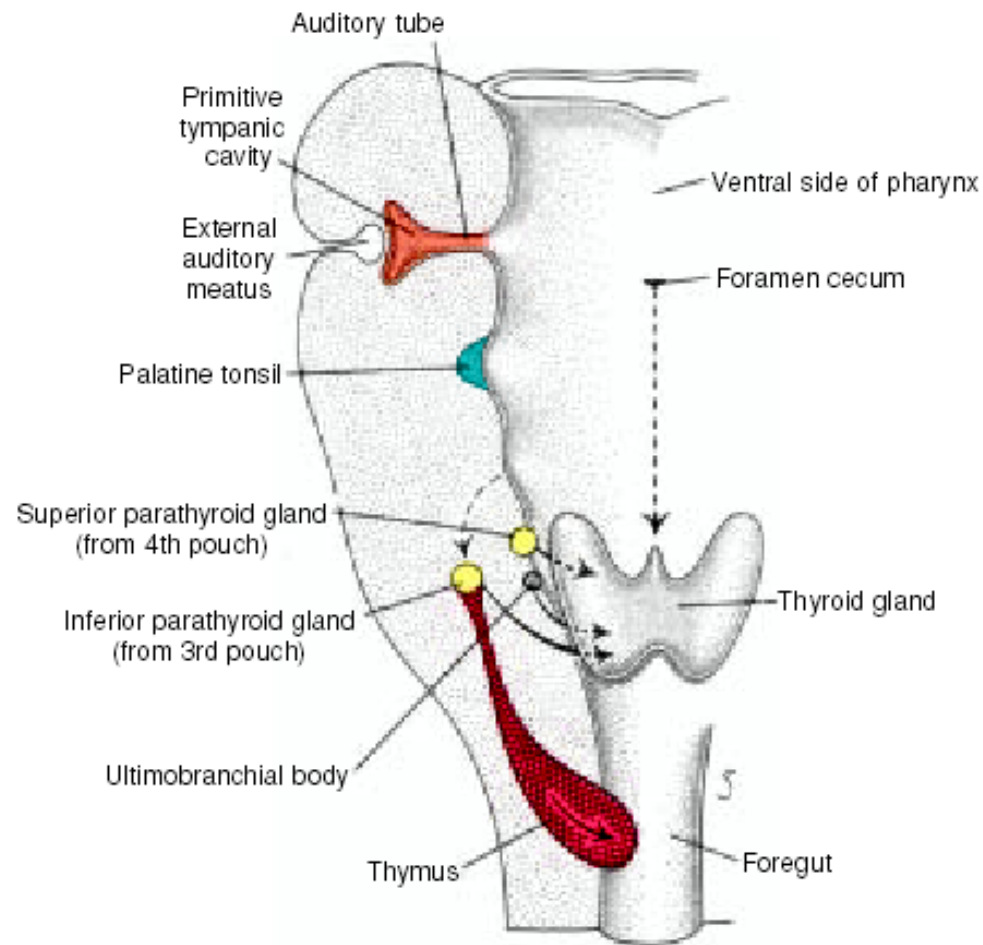
Thyroglossal cyst







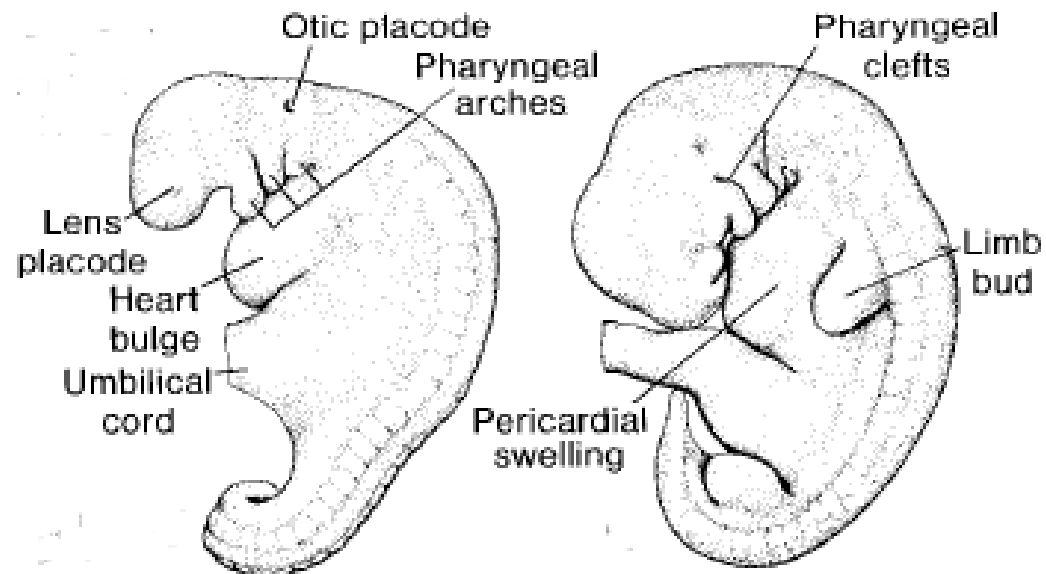

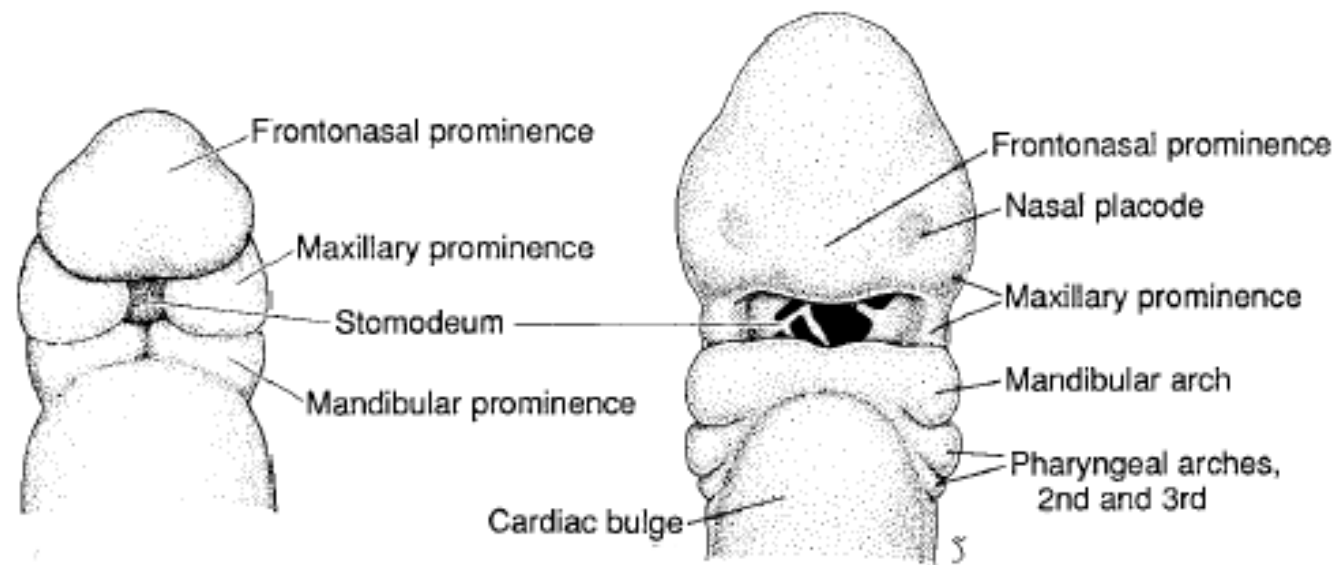

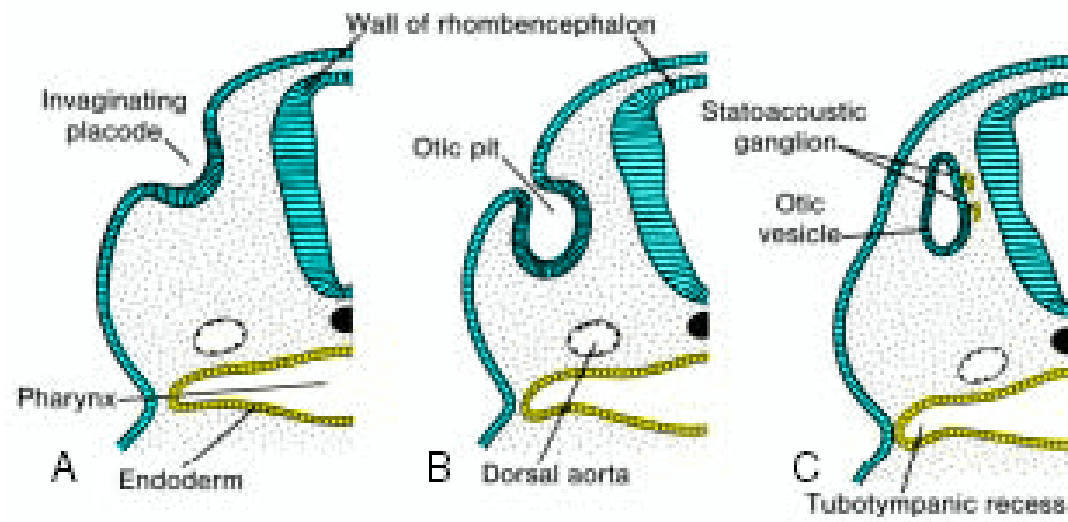

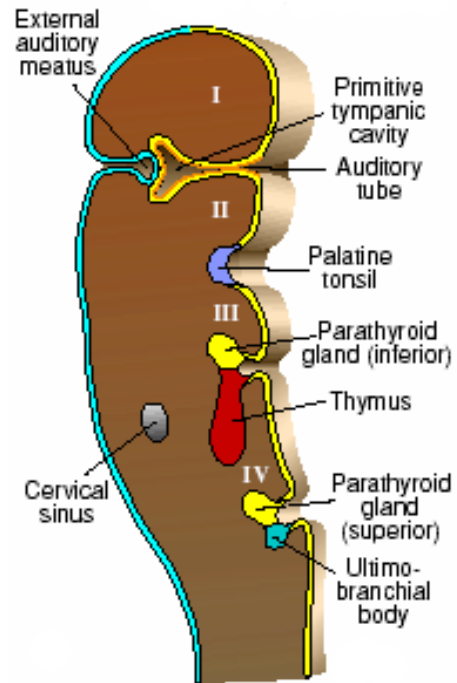

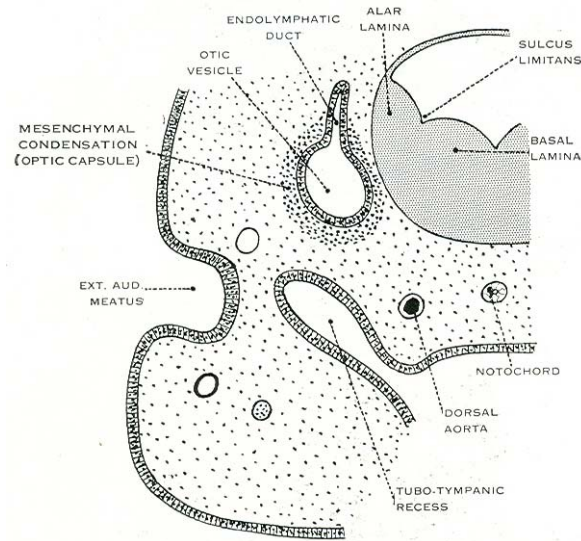

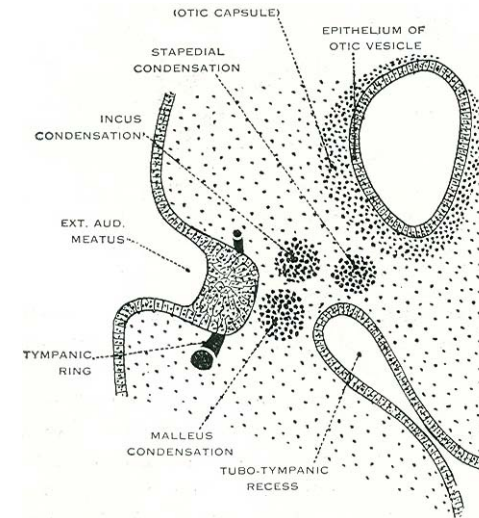

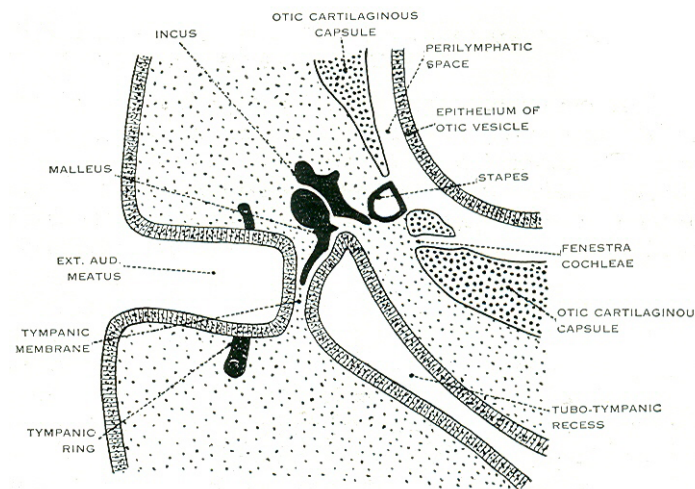

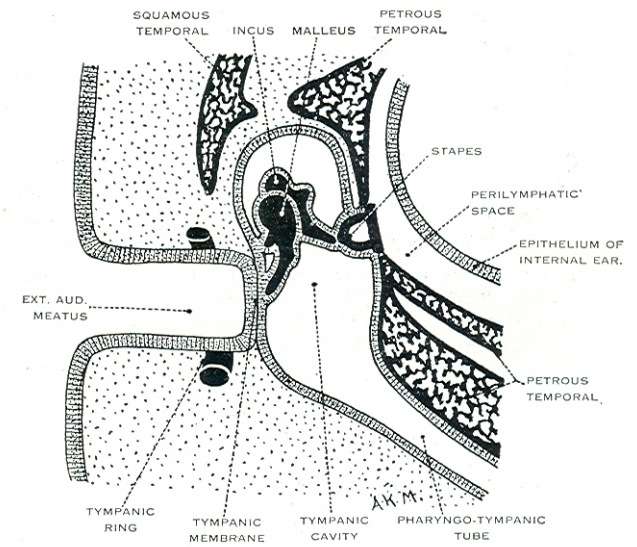

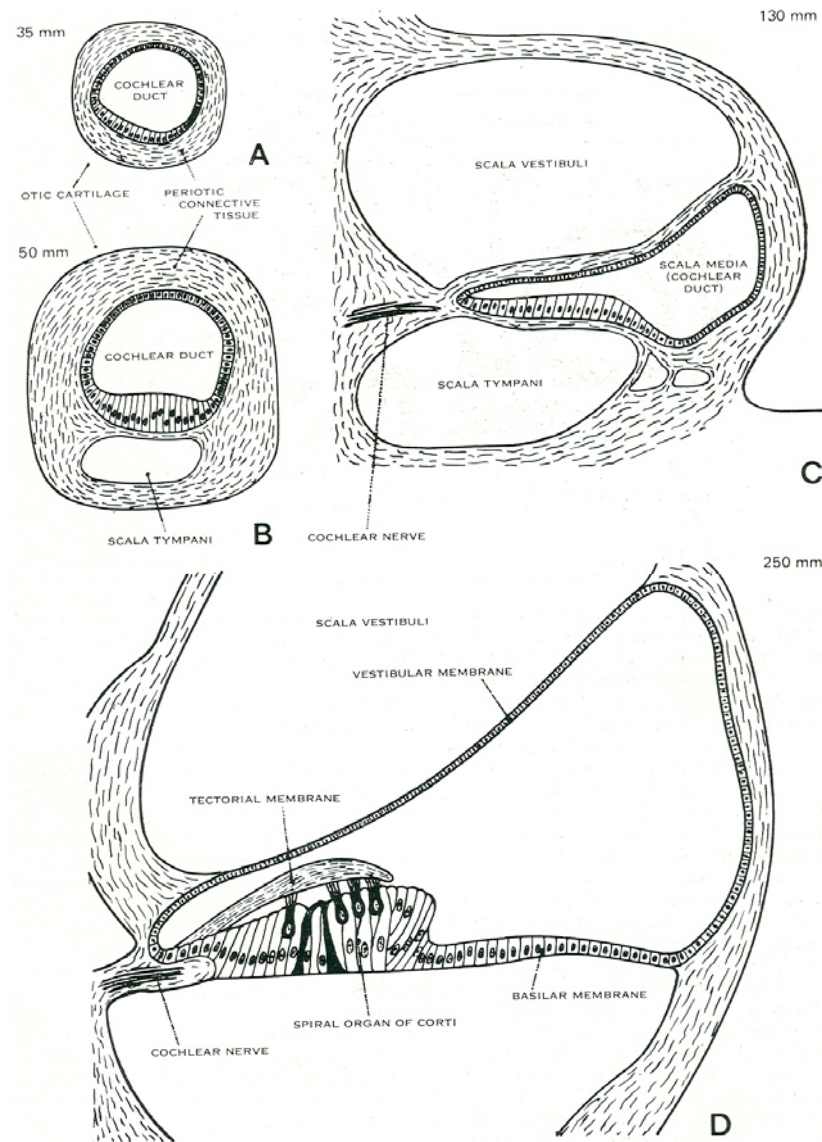

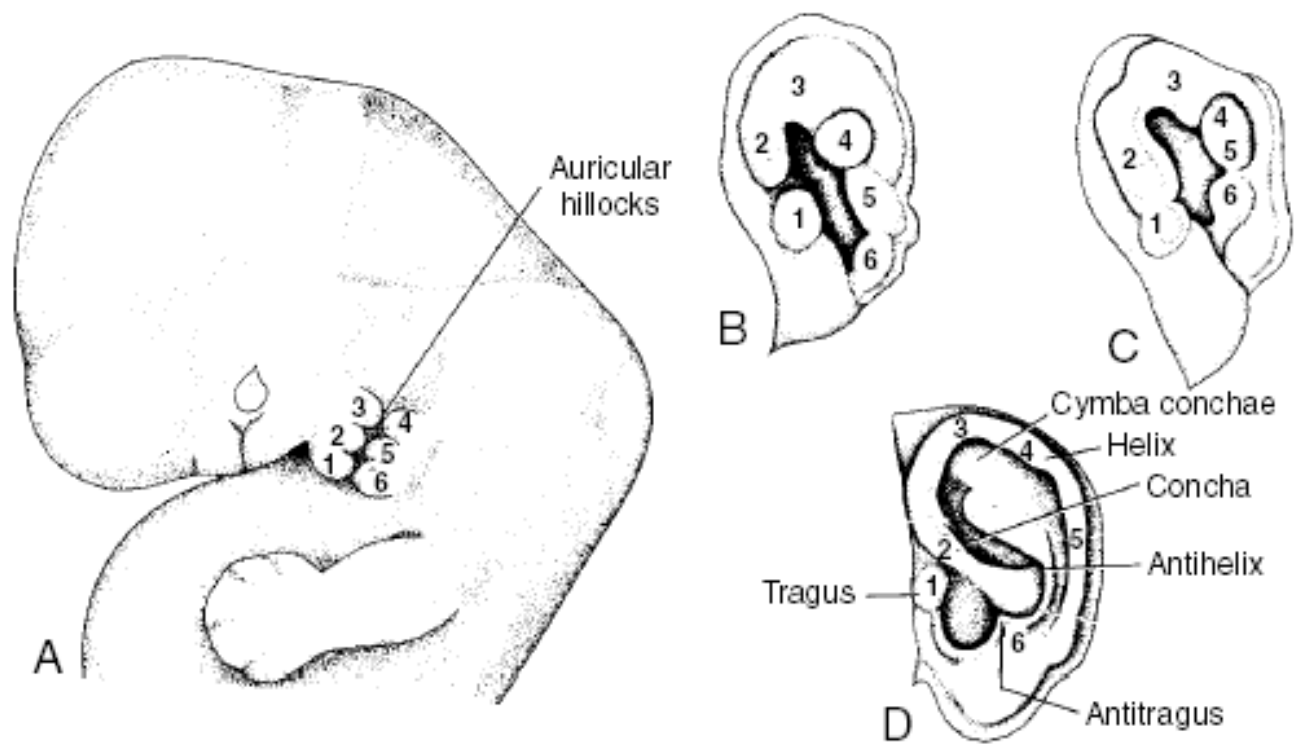

Congenital Anomalies of Pinna

1. Absence/Incomplete/Abnormal pinna
2. Absent/Bifid lobule
3. Fusion of auricle with side of head
4. Abnormal lateral protrusion
5. Stenosis/Atresia of external auditory meatus
6. Preauricular pits/tags



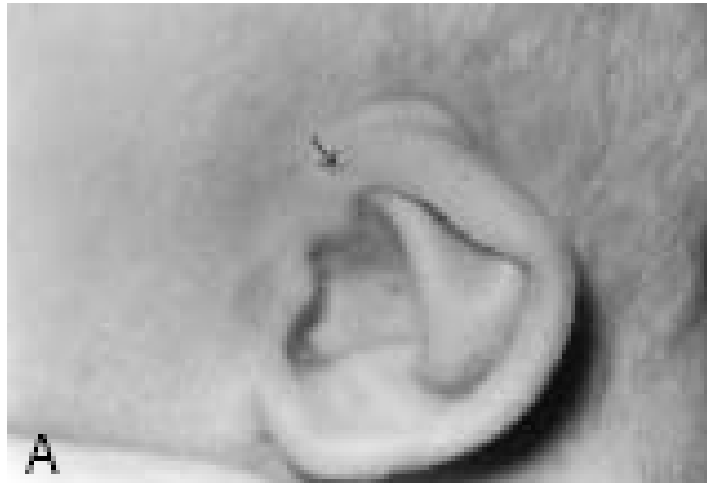

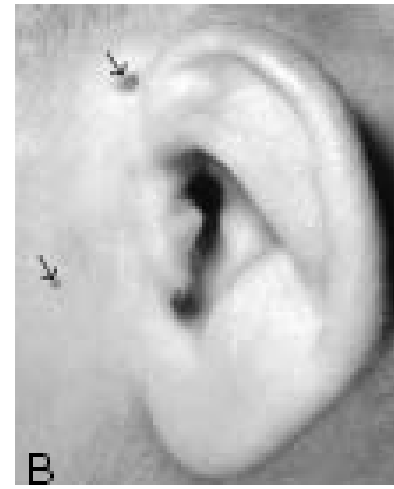

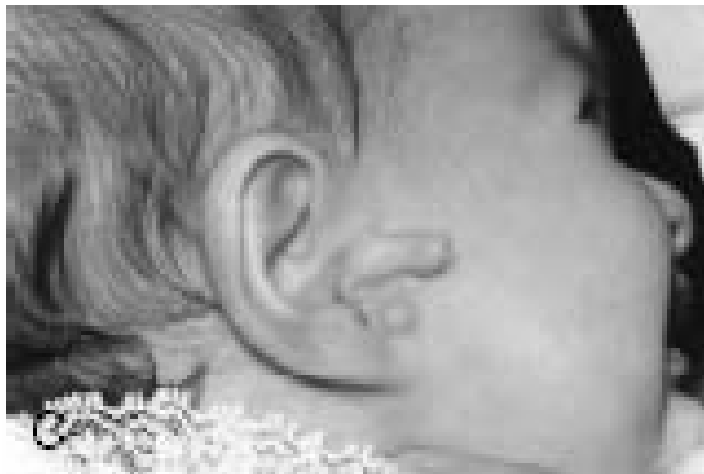

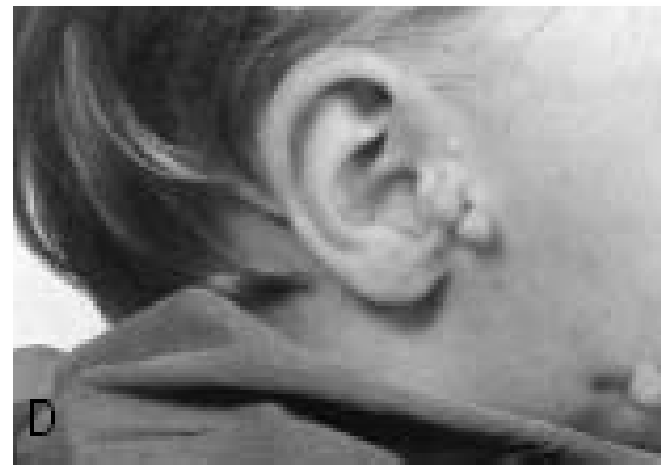

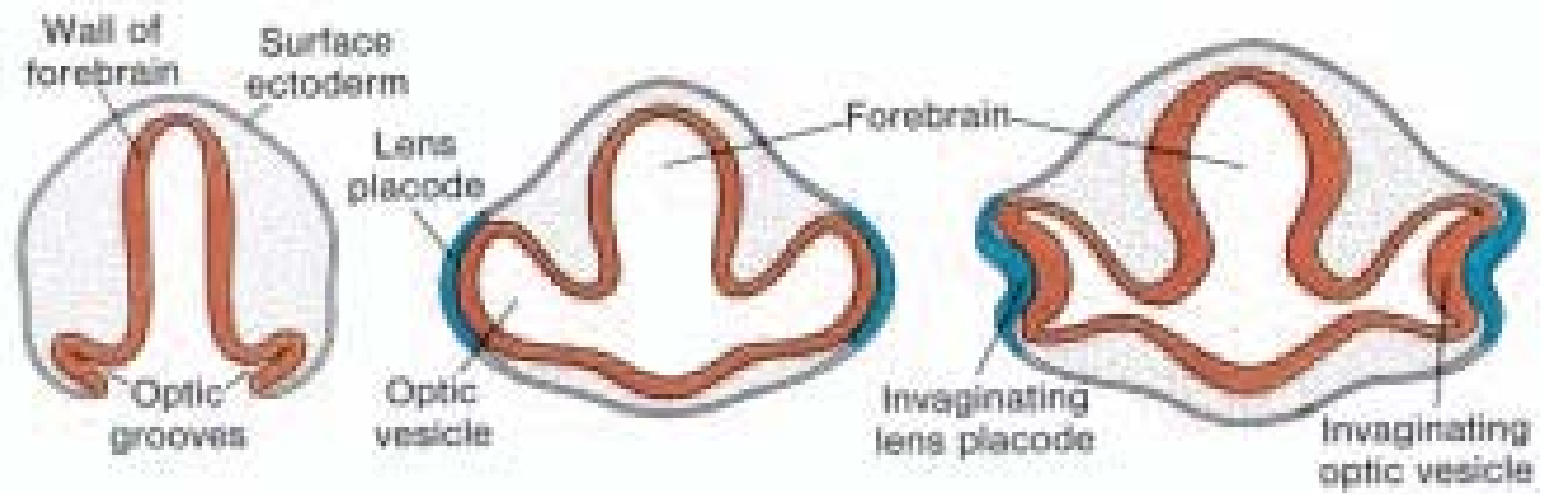

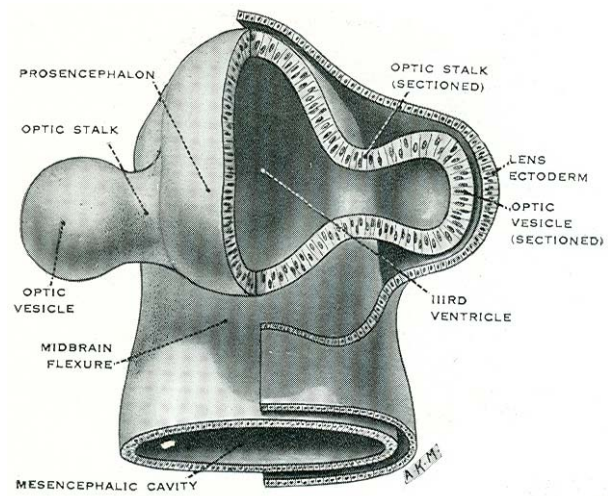

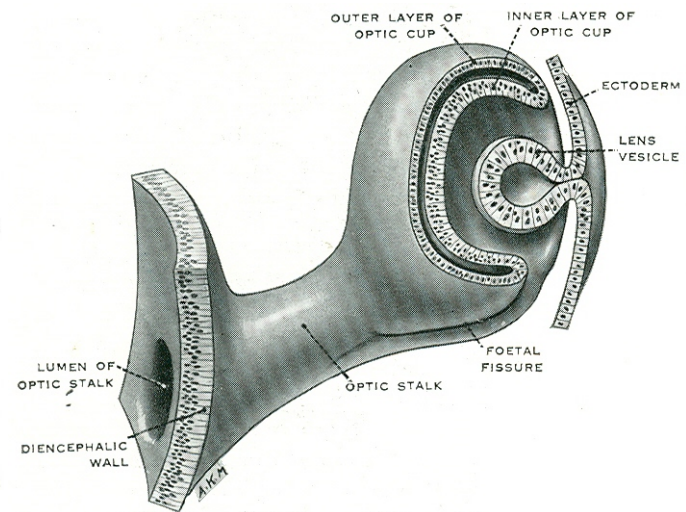

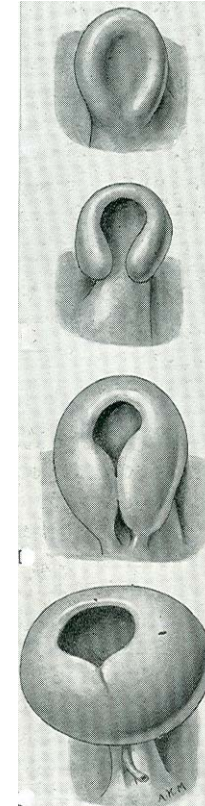

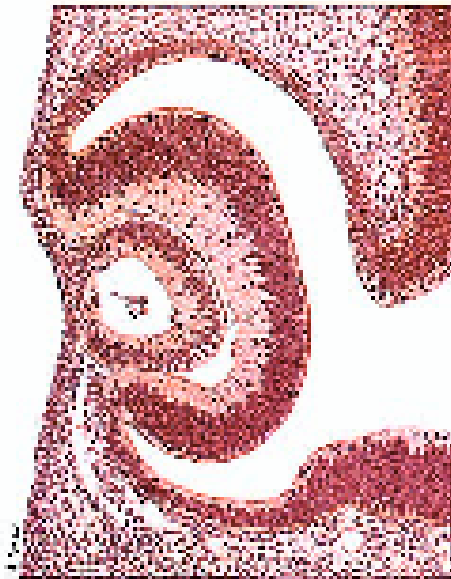

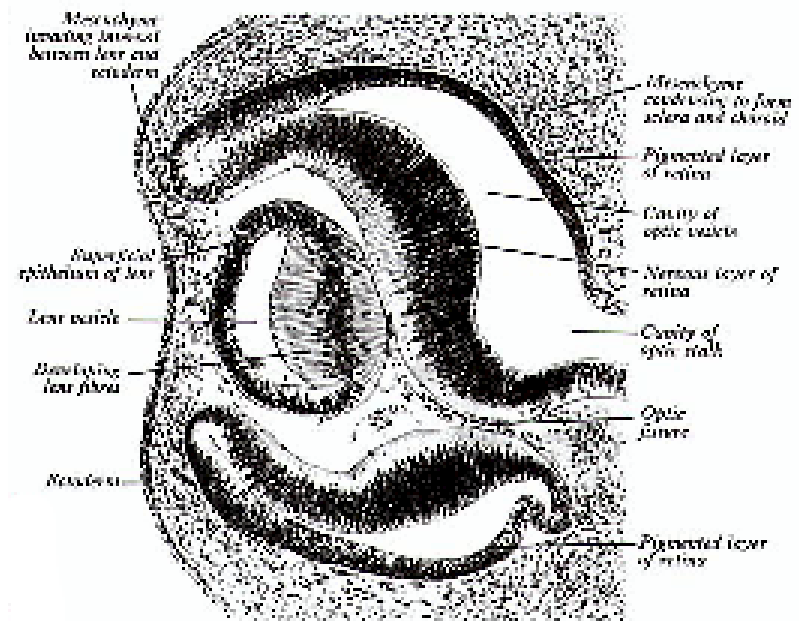

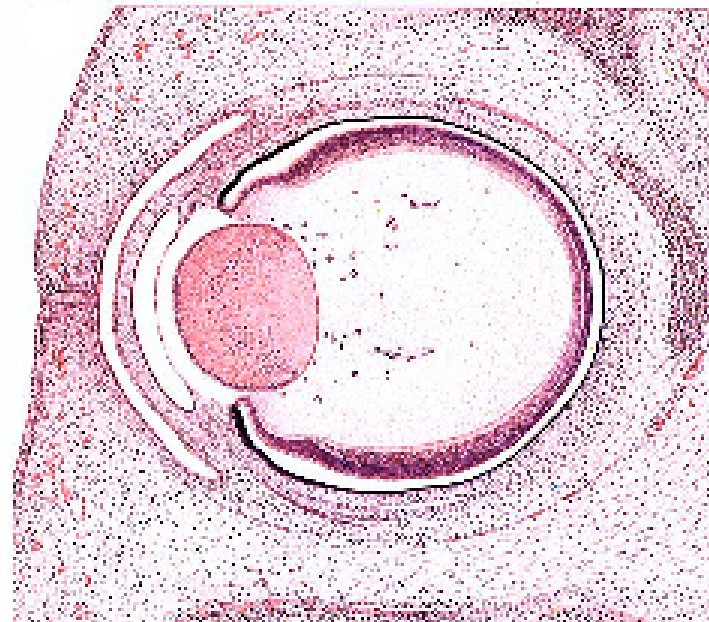

Congenital Anomalies of Eye

1. Anophthalmos/Microphthalmos
2. Cyclopia/Synophthalmos



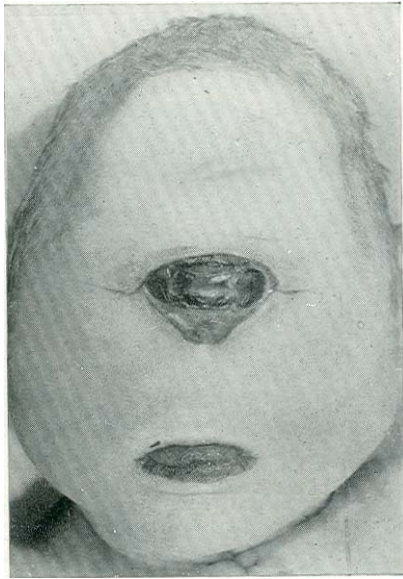

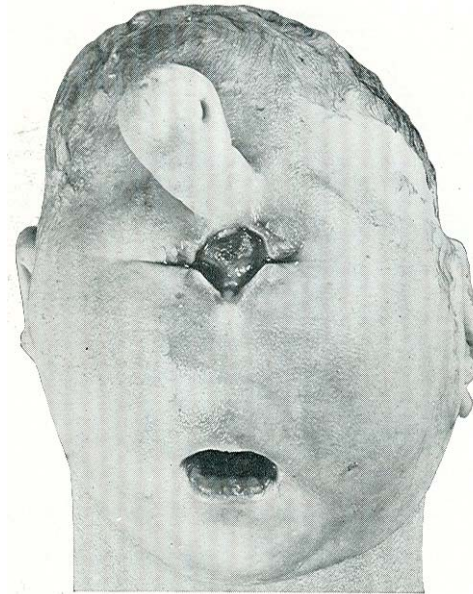

3. Coloboma Iridis



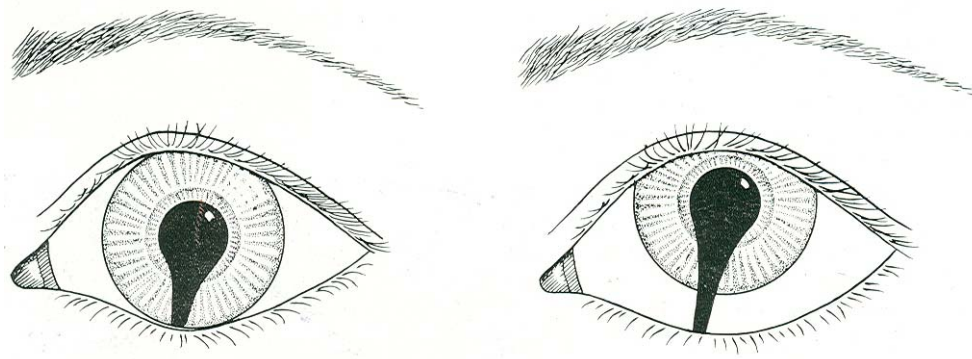

4. Congenital Cataracts

5. Congenital Aphakia

